## Medula Espinhal



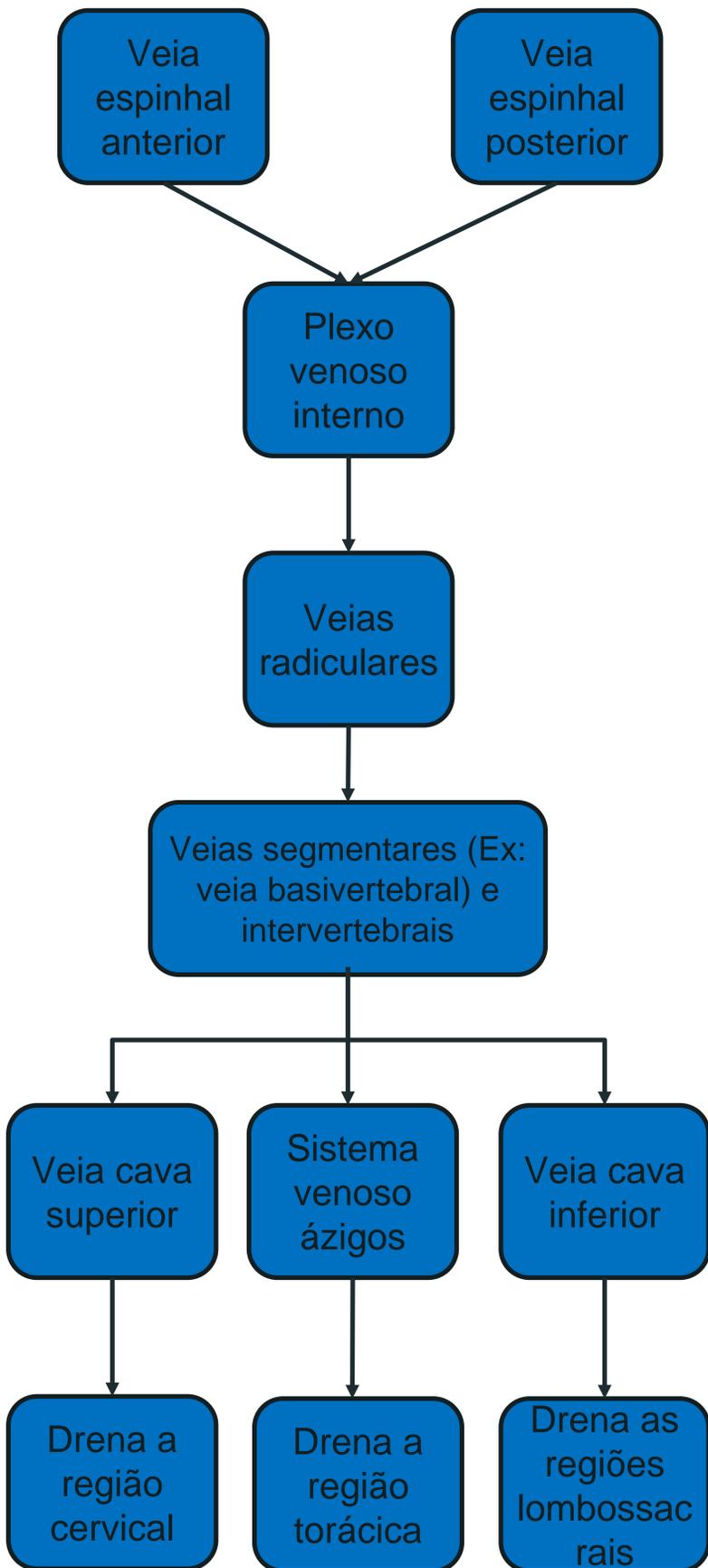

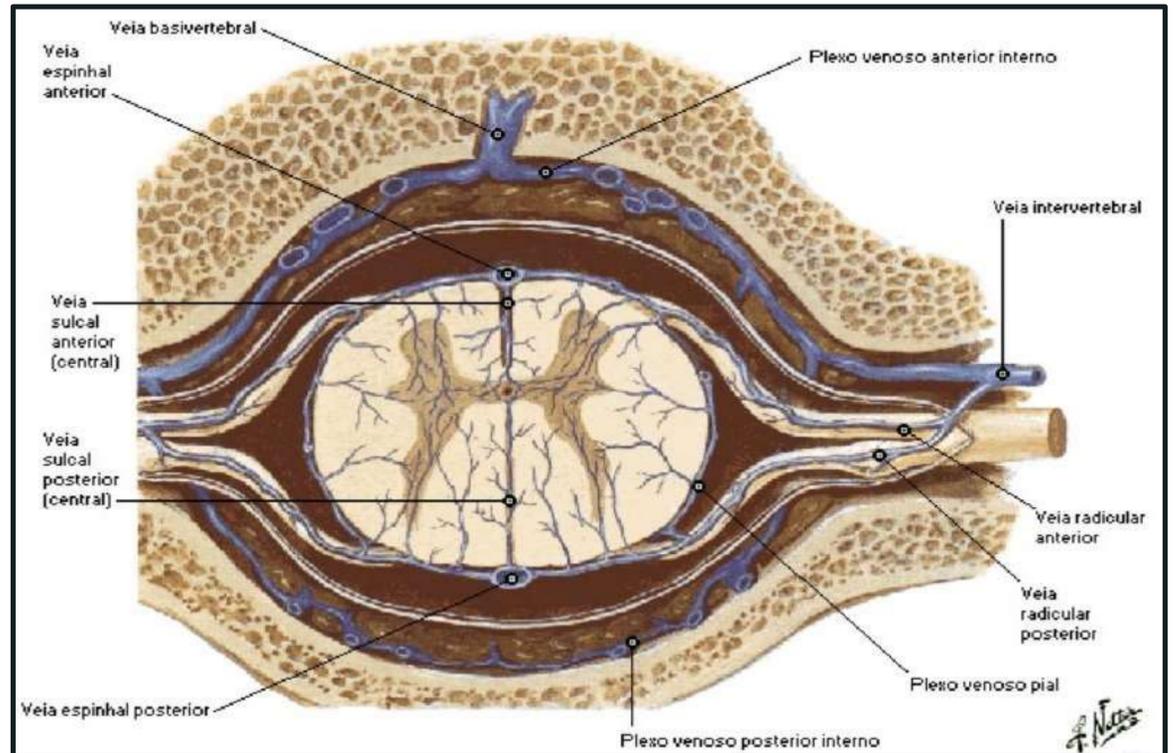

Fonte: Atlas de Anatomia- Netter

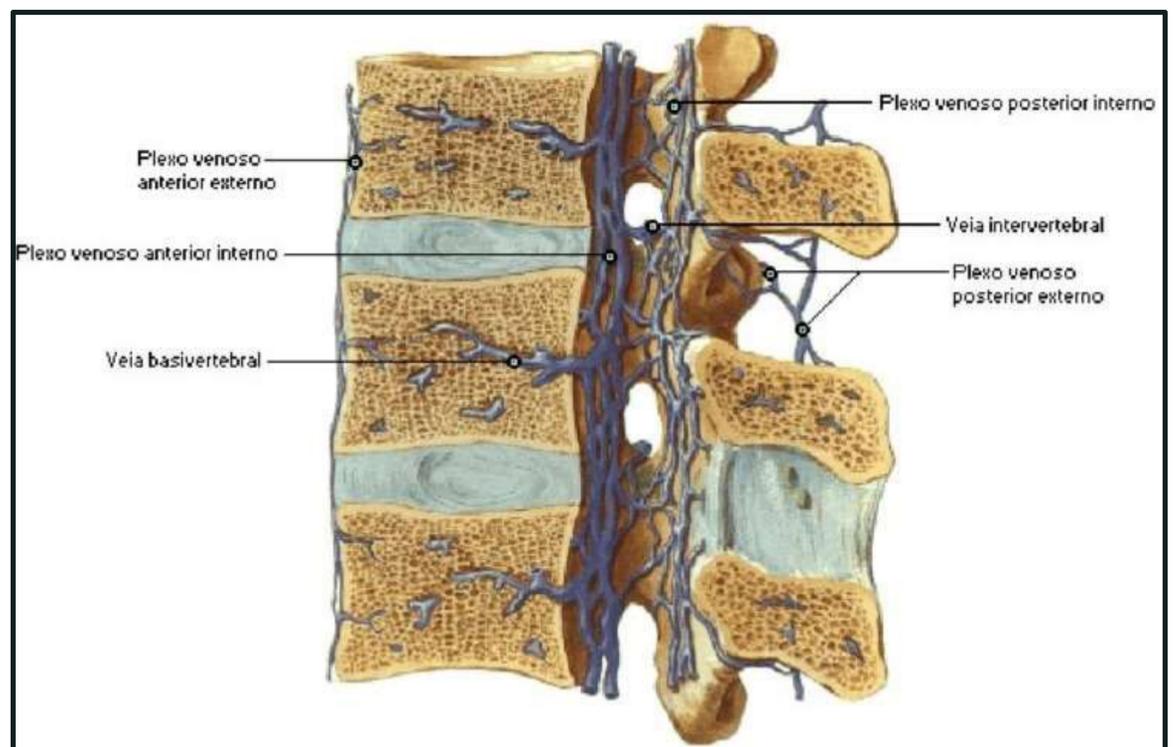

Fonte: Atlas de Anatomia- Netter

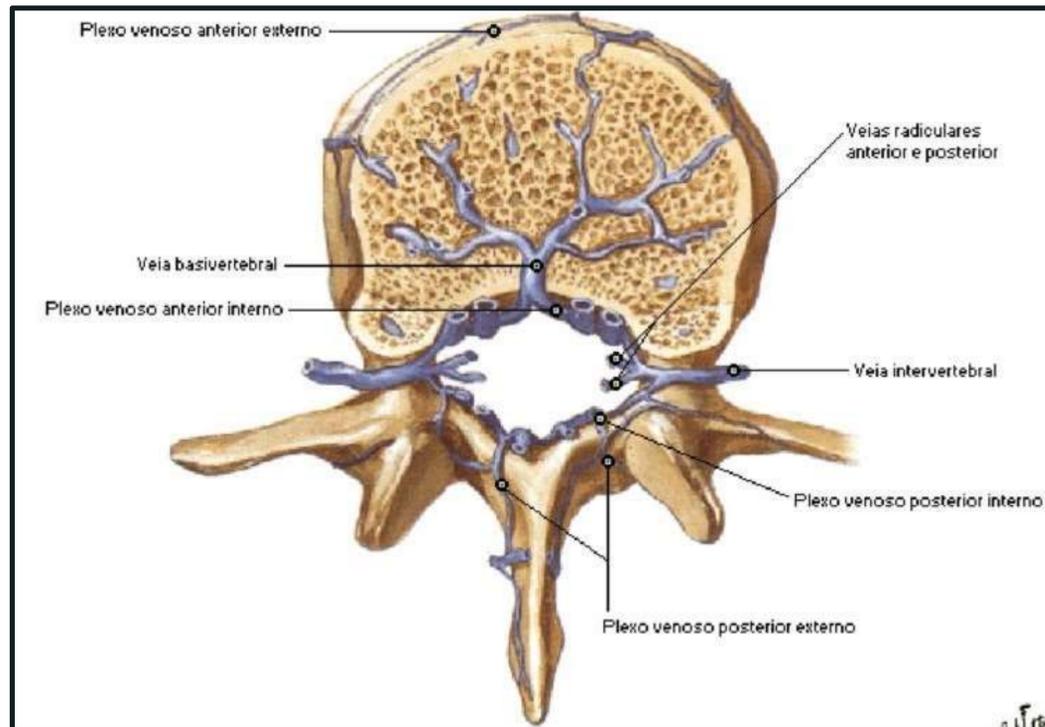

Fonte: Atlas de Anatomia- Netter

Encéfalo



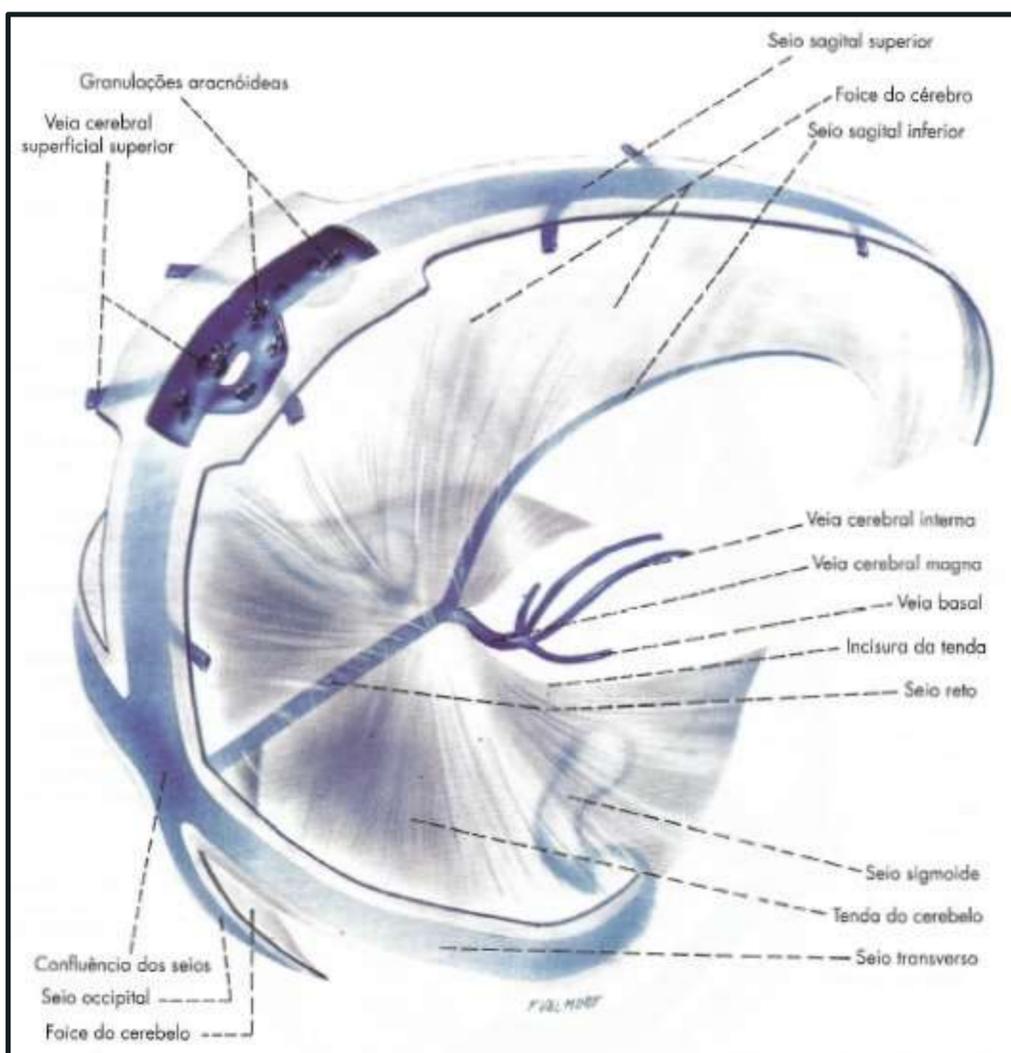

Fonte: Neuroanatomia Funcional- Ângelo Machado



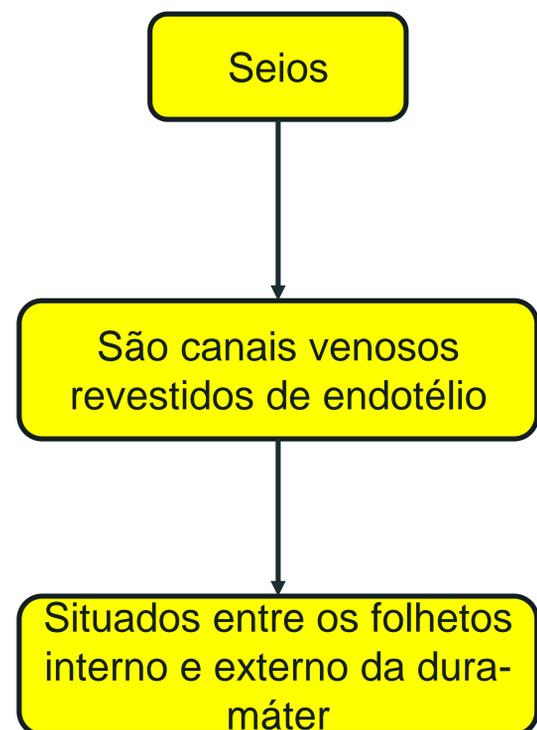

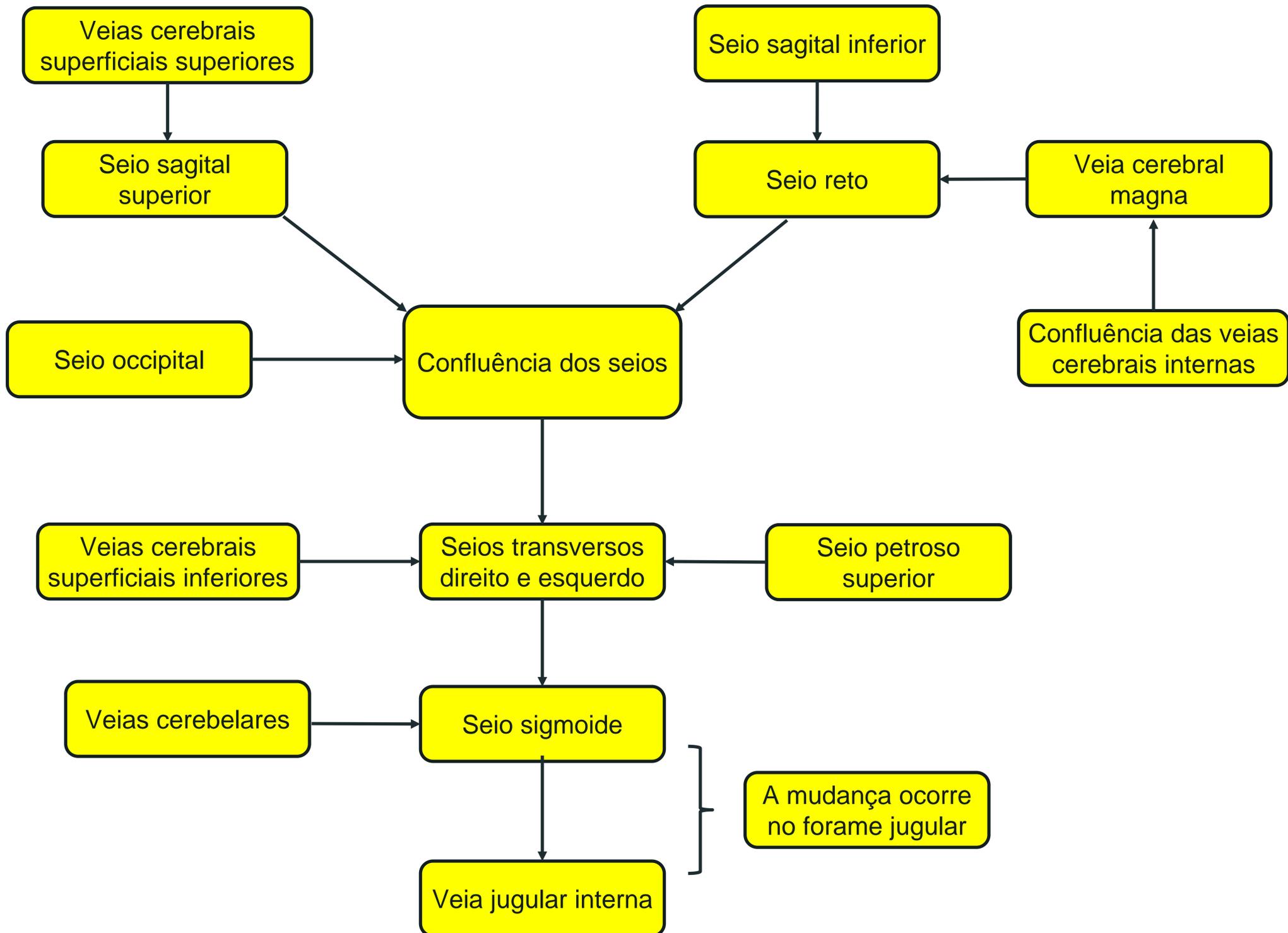

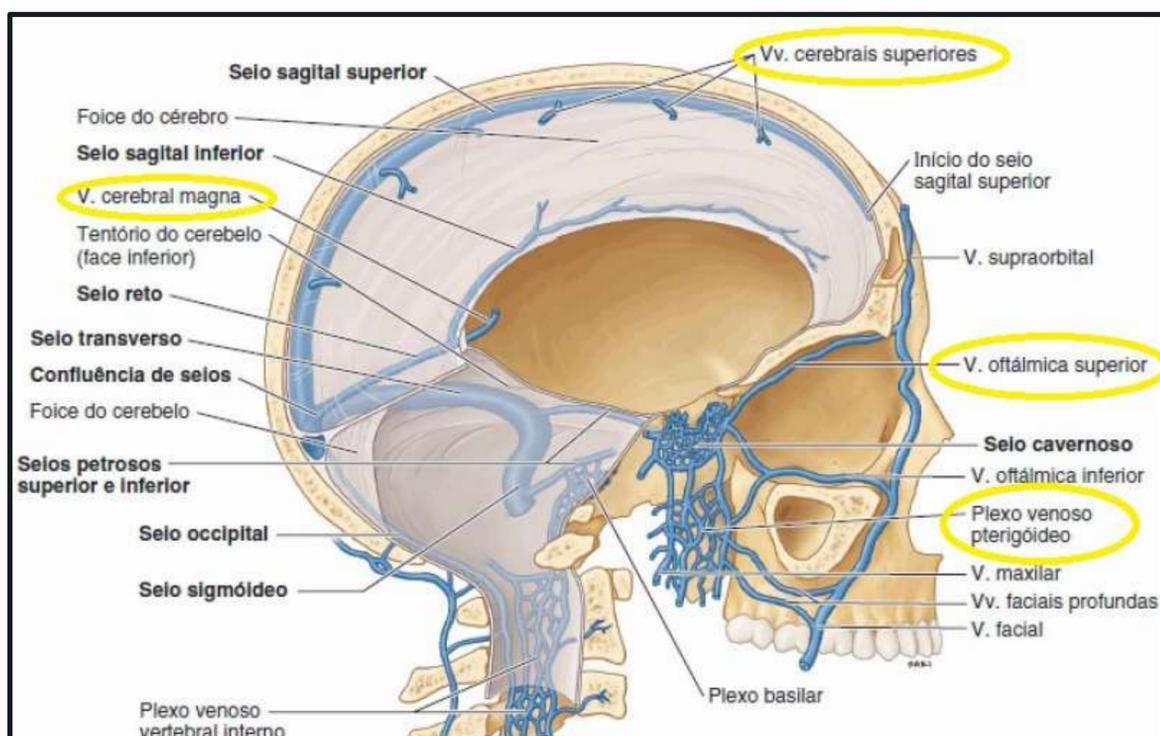

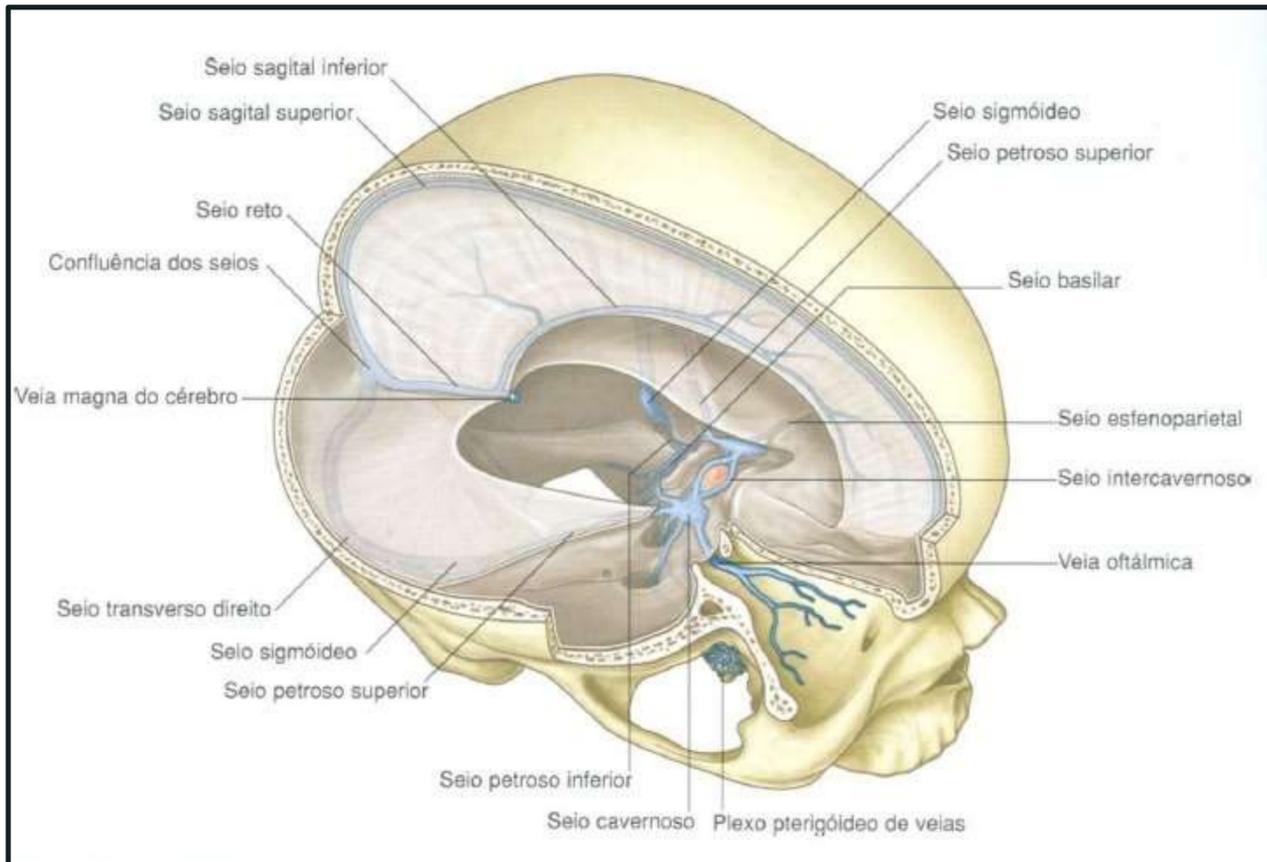

Fonte: Anatomia para estudantes- Gray's



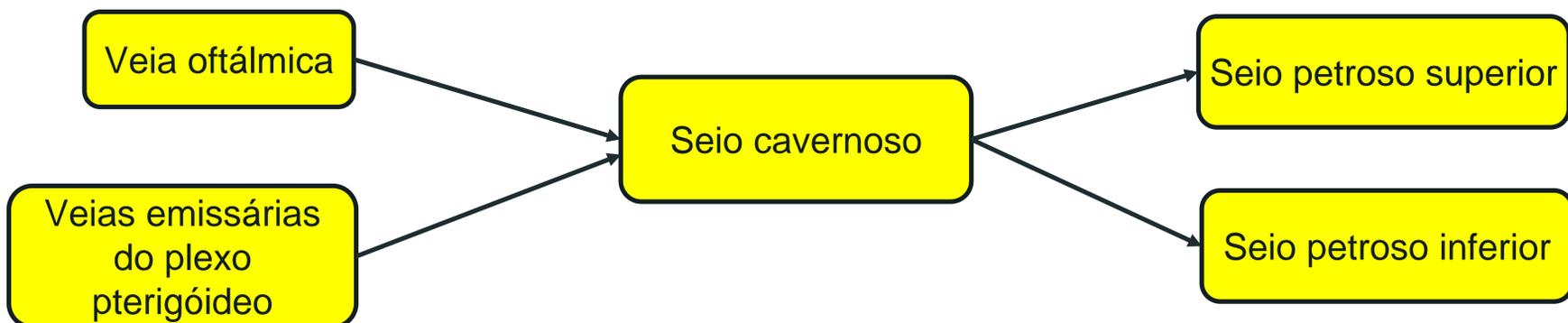

Infecções superficiais da face podem-se propagar ao seio cavernoso, tornando-se intracranianas



Devido às comunicações entre as veias oftálmicas, tributárias do seio cavernoso, e a veia angular, que drena a região nasal