ÍLIO



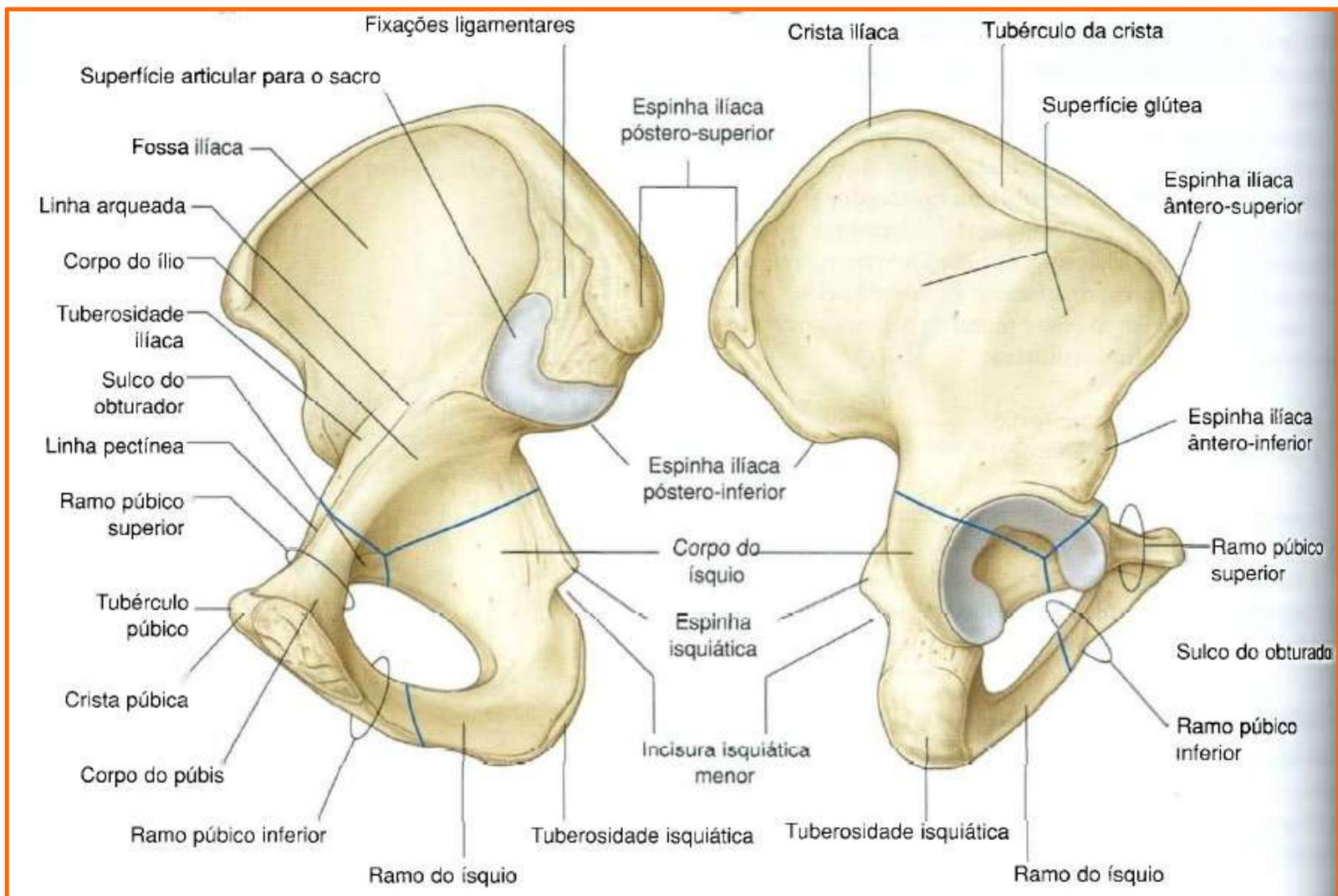

Fonte: Anatomia para Estudantes- Gray's



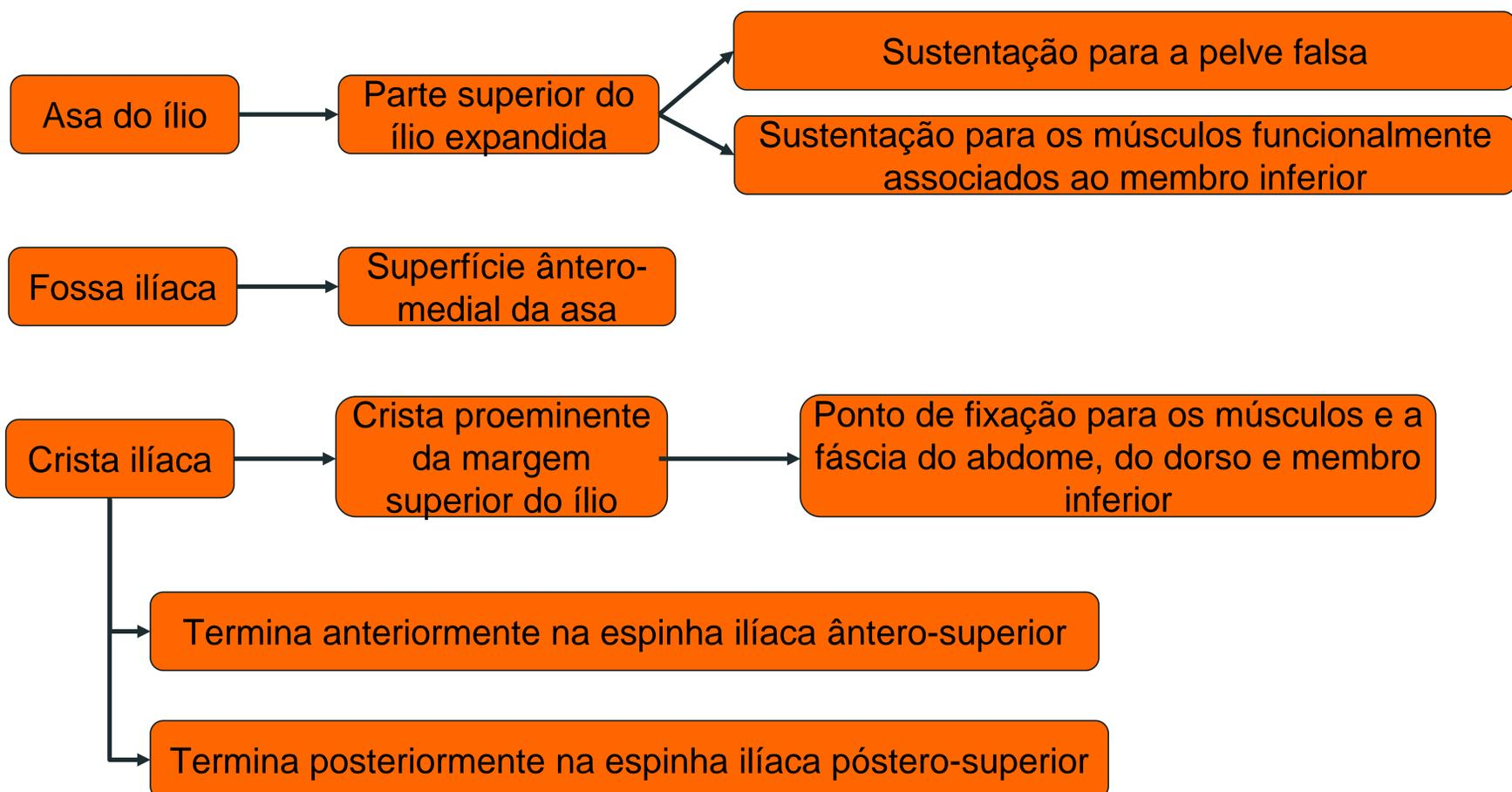

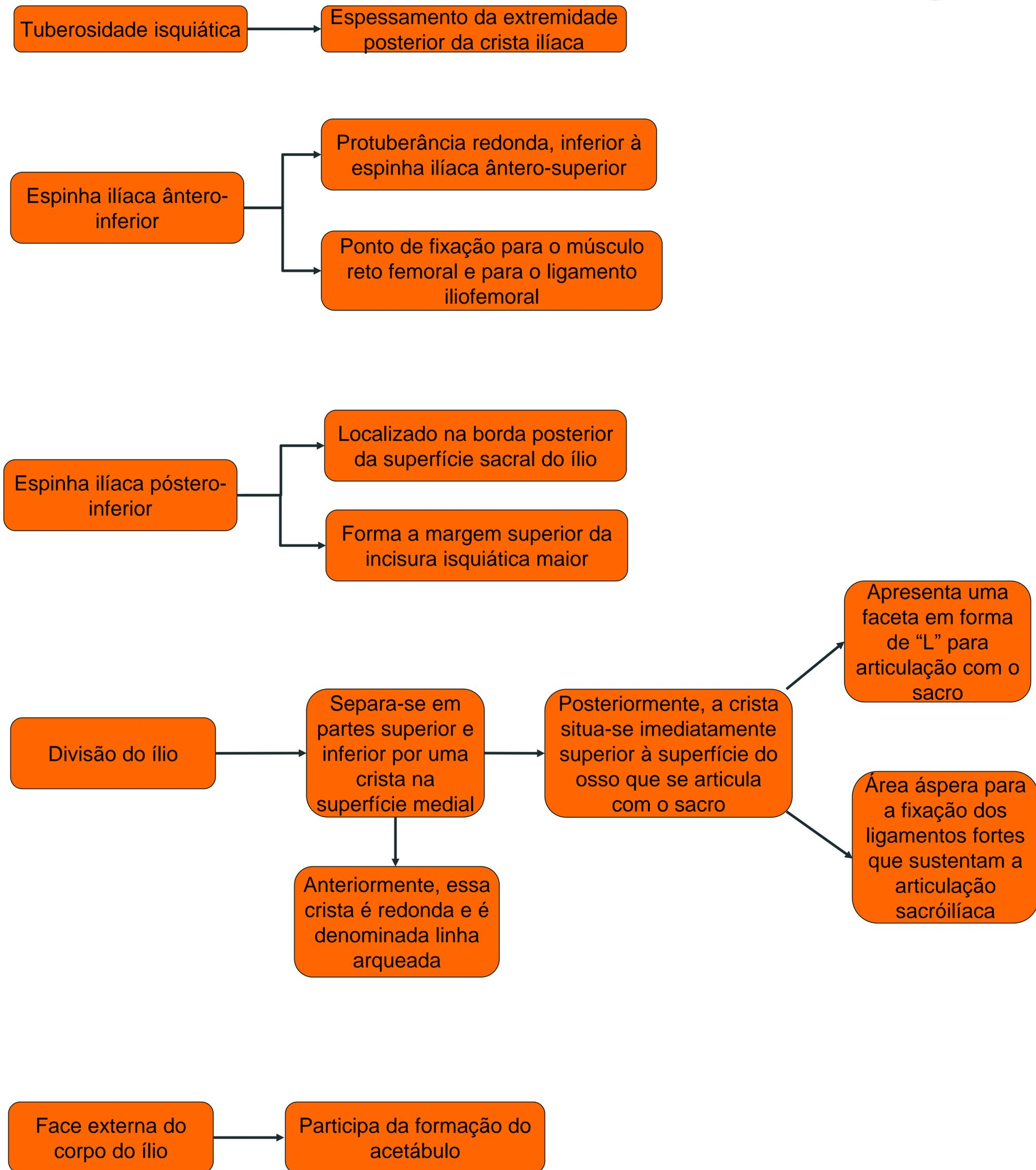

## PÚBIS

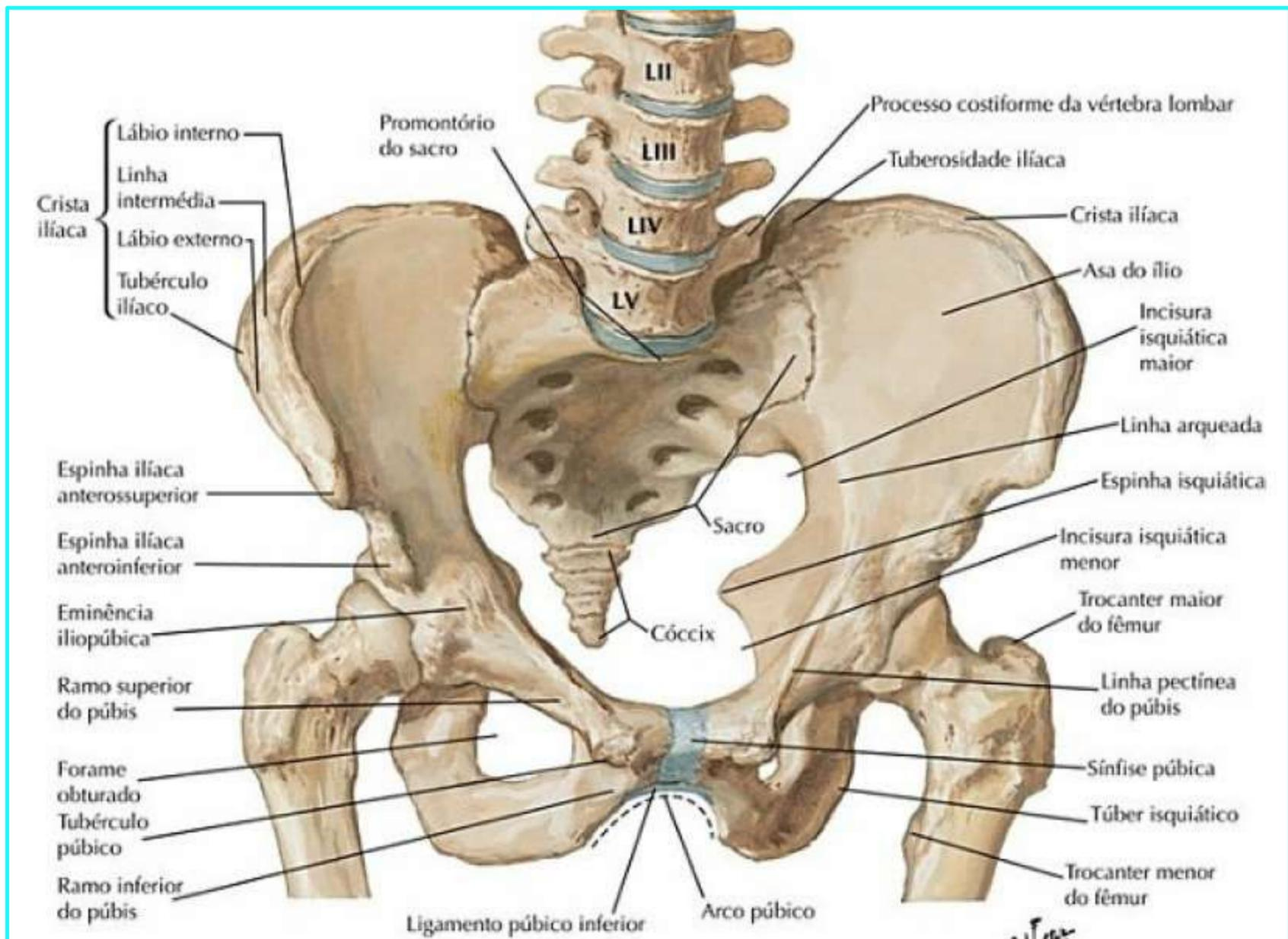

Fonte: Atlas de Anatomia- Netter

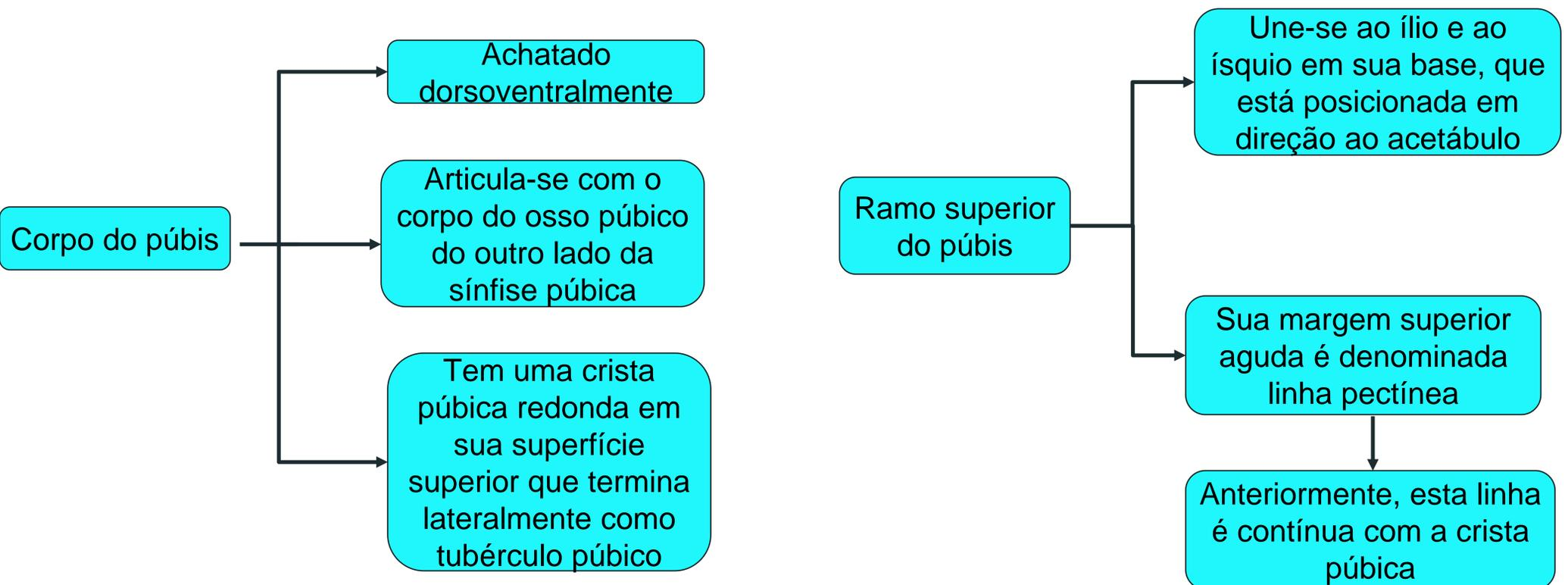

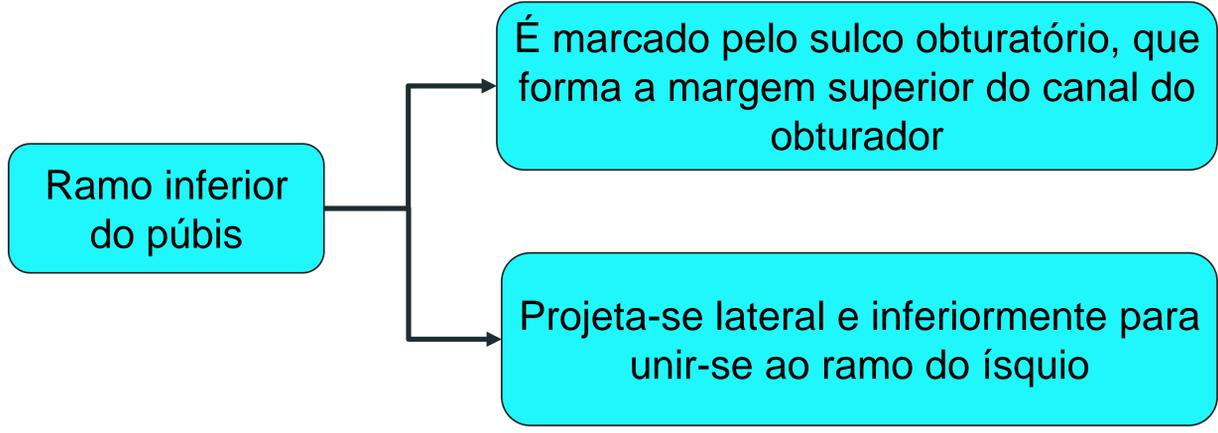

## ÍSKUIO

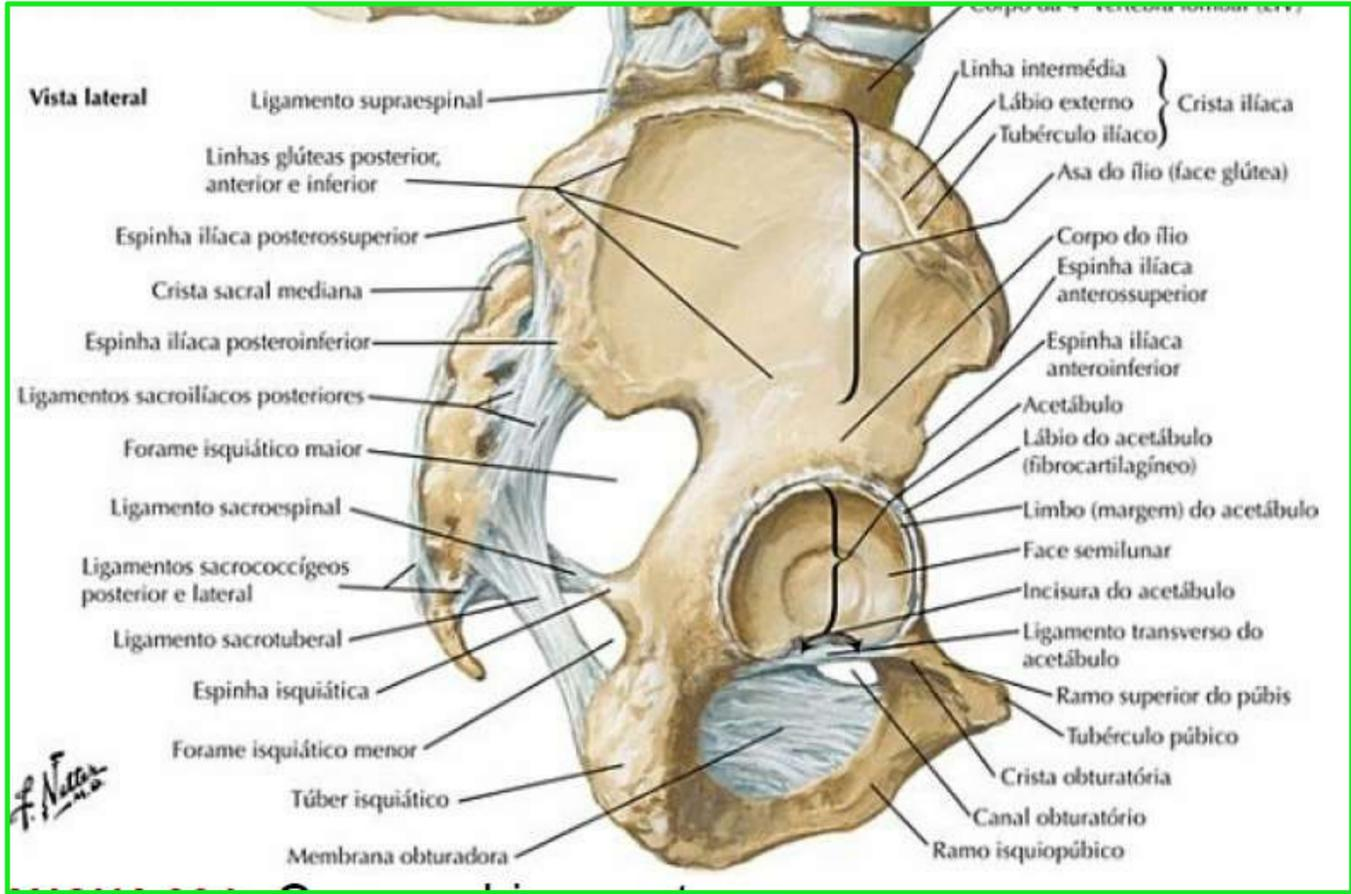

Fonte: Atlas de Anatomia- Netter

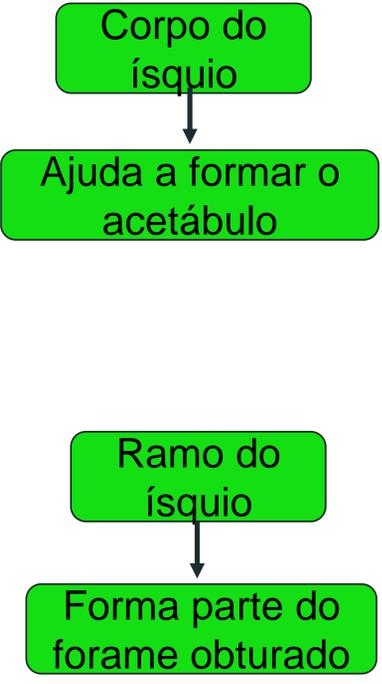

**Espinha isquiática** → Proeminência na margem posterior do osso que separa a incisura isquiática maior da incisura isquiática menor

**Tuberosidade isquiática** → Localizada na parte póstero-inferior do osso → Local importante para a fixação de músculos da extremidade inferior e para a sustentação do corpo na posição sentada



SACRO



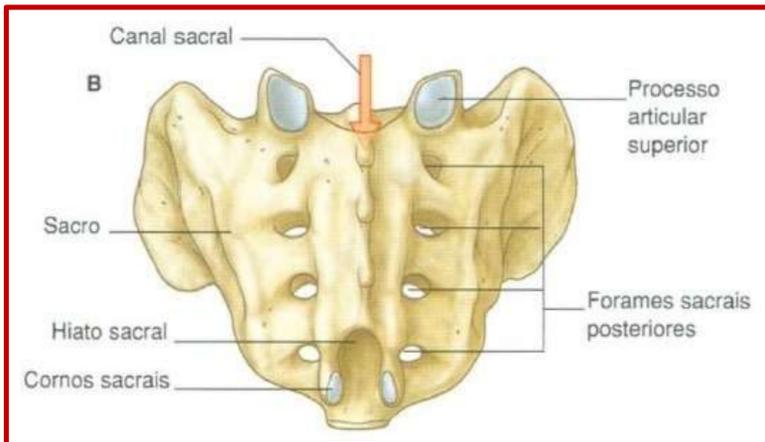

Fonte: Anatomia para Estudantes- Gray's

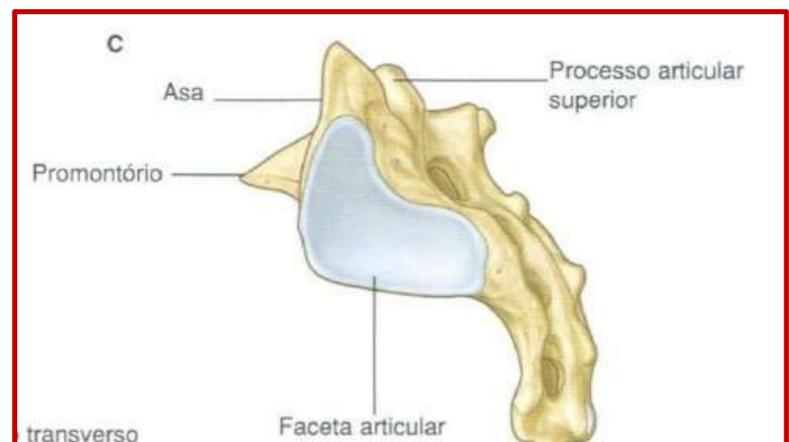

Fonte: Anatomia para Estudantes- Gray's

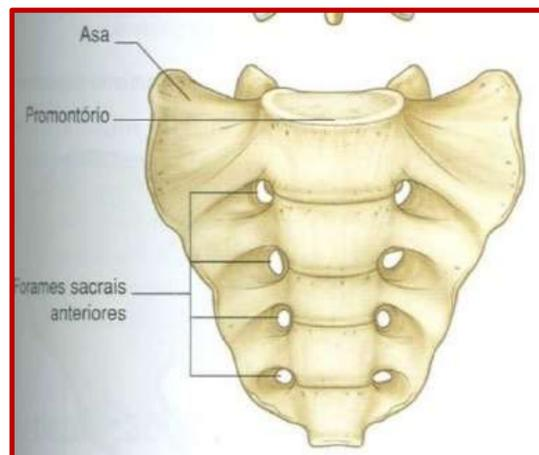

Fonte: Anatomia para Estudantes- Gray's





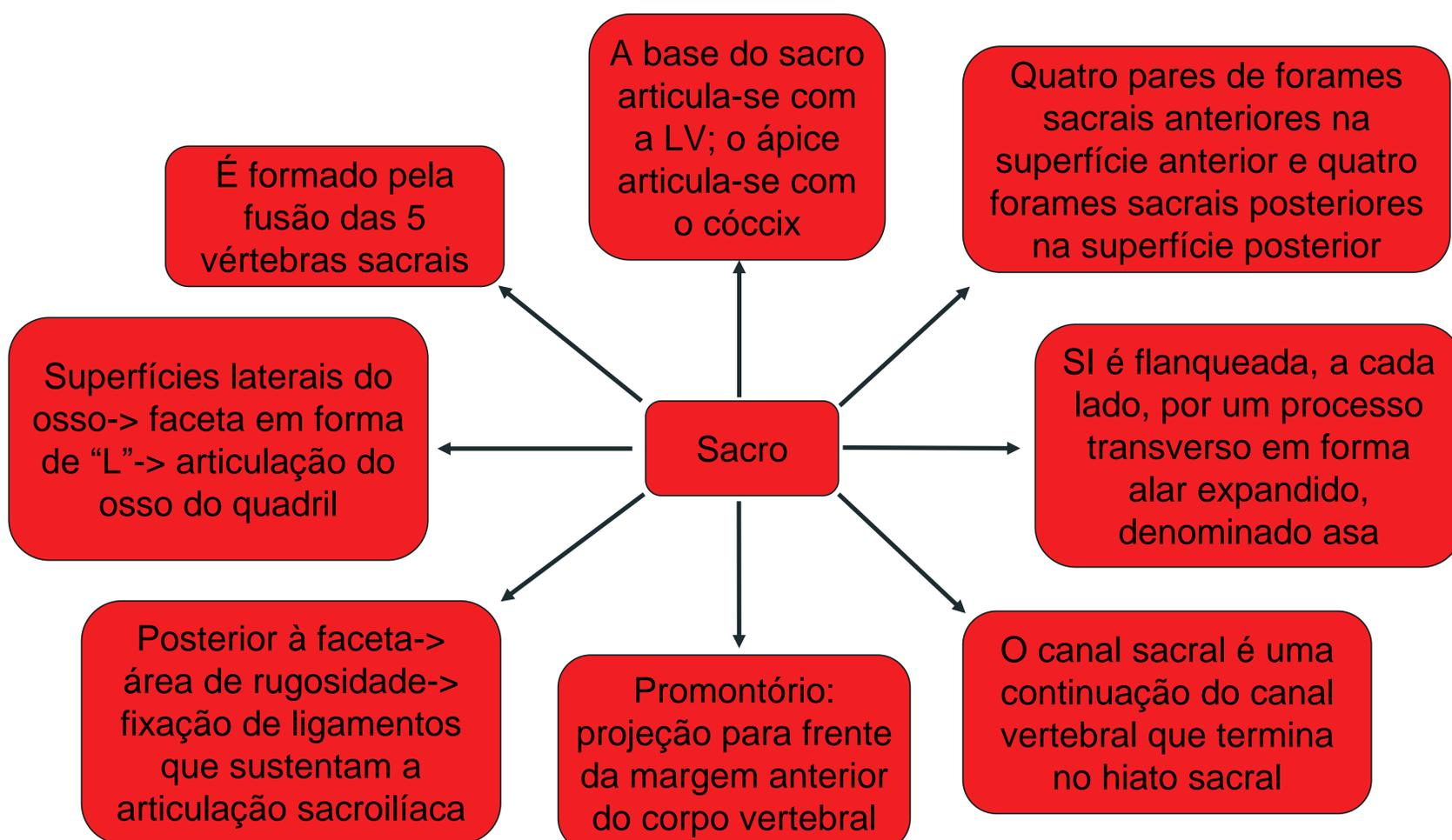

CÓCCIX



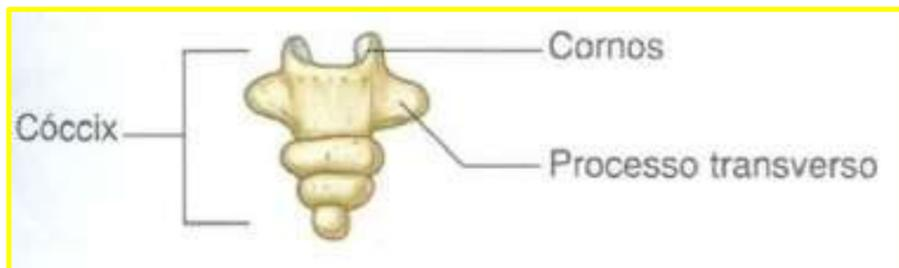

Fonte: Anatomia para Estudantes- Gray's

