Esqueleto do pescoço →



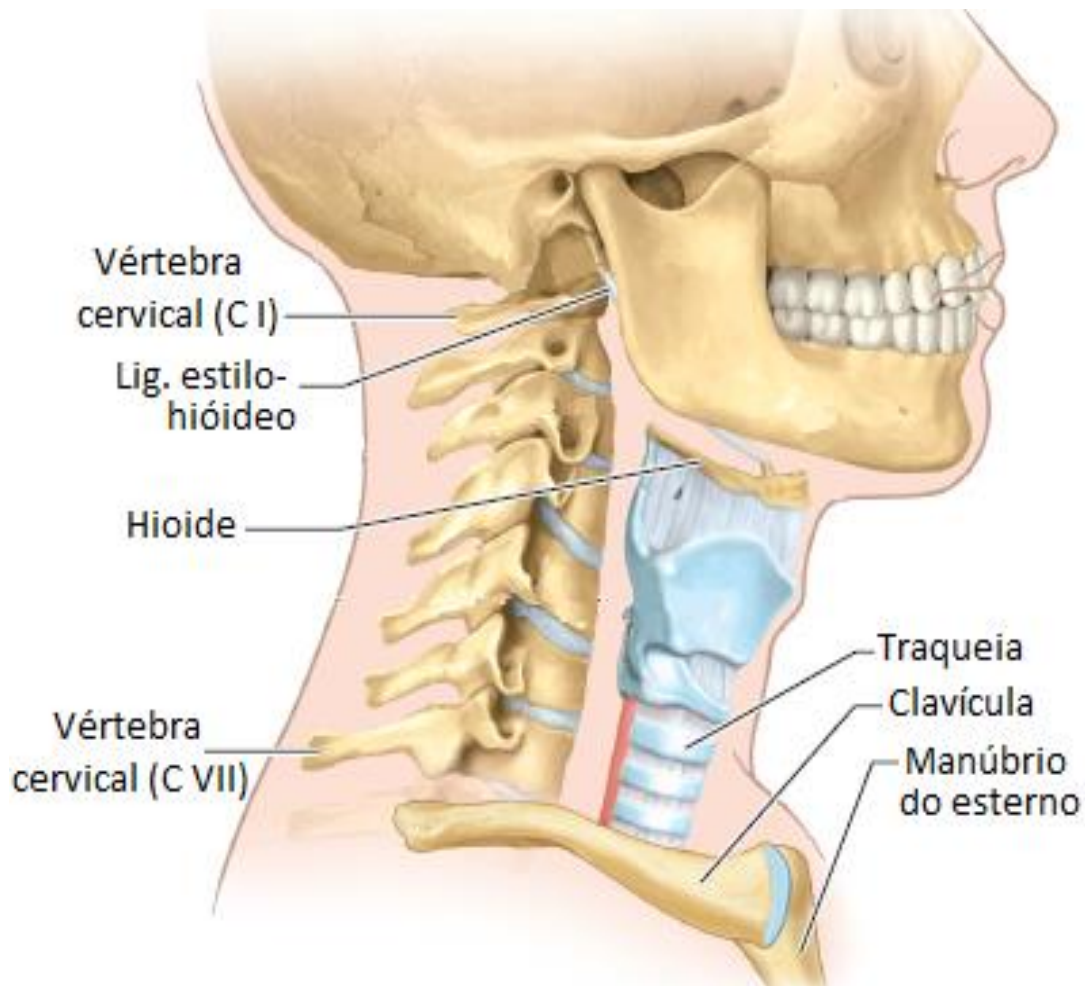

7 vértebras
cervicais
(axial)



Ossos hioide
(axial)



Manúbrio do
esterno
(axial)



Clavículas
(apendicular)

HIOIDE

- Osso móvel
- local de inserção para os músculos anteriores do pescoço



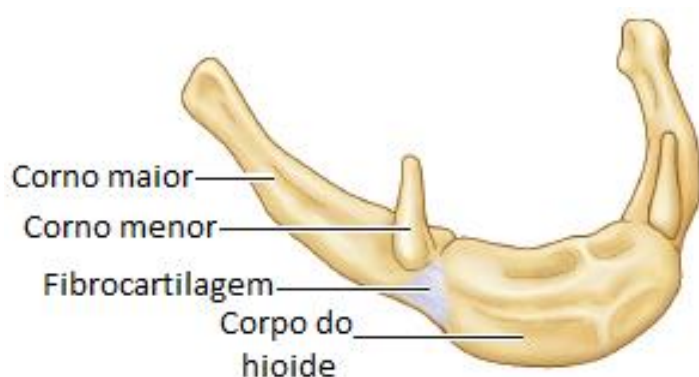

Vista anterolateral direita

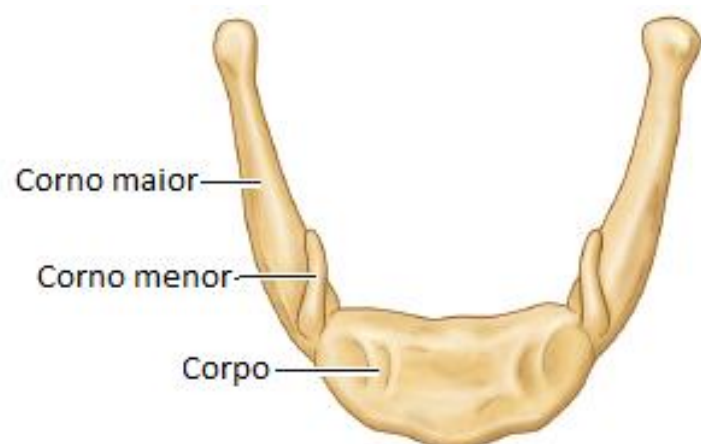

Vista anterossuperior

VÉRTEBRAS CERVICAIS

Atípicas (C I, C II e C VII) - Vistas Superiores

C I - Atlas



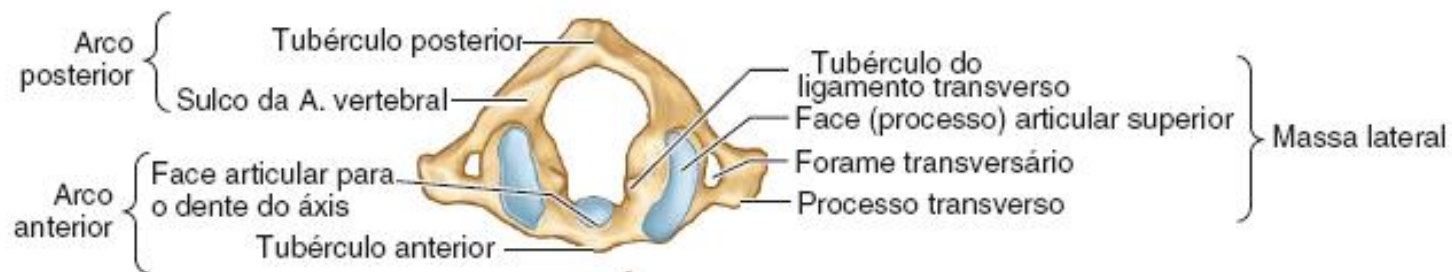

C I - Áxis



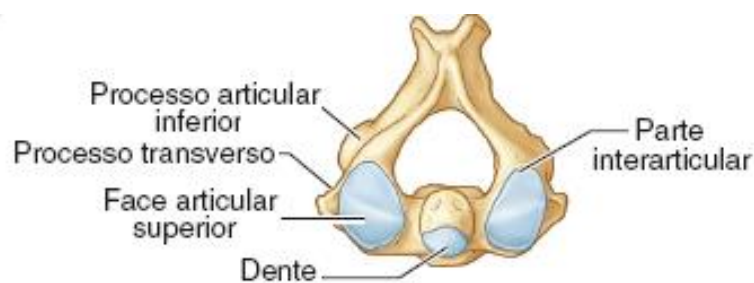

C VII - Proeminente



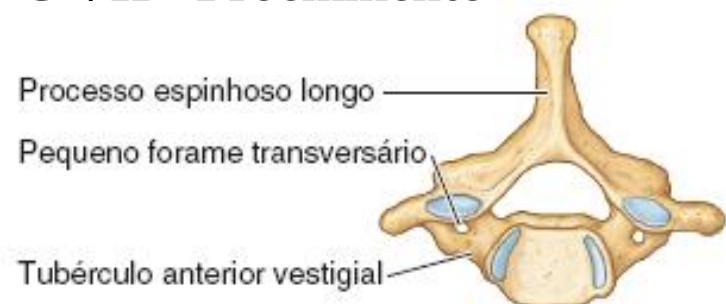

Típicas (C III, C IV, C V e C VI) - Vistas Superiores

