REGIÃO CERVICAL LATERAL (Trígono Cervical Posterior)



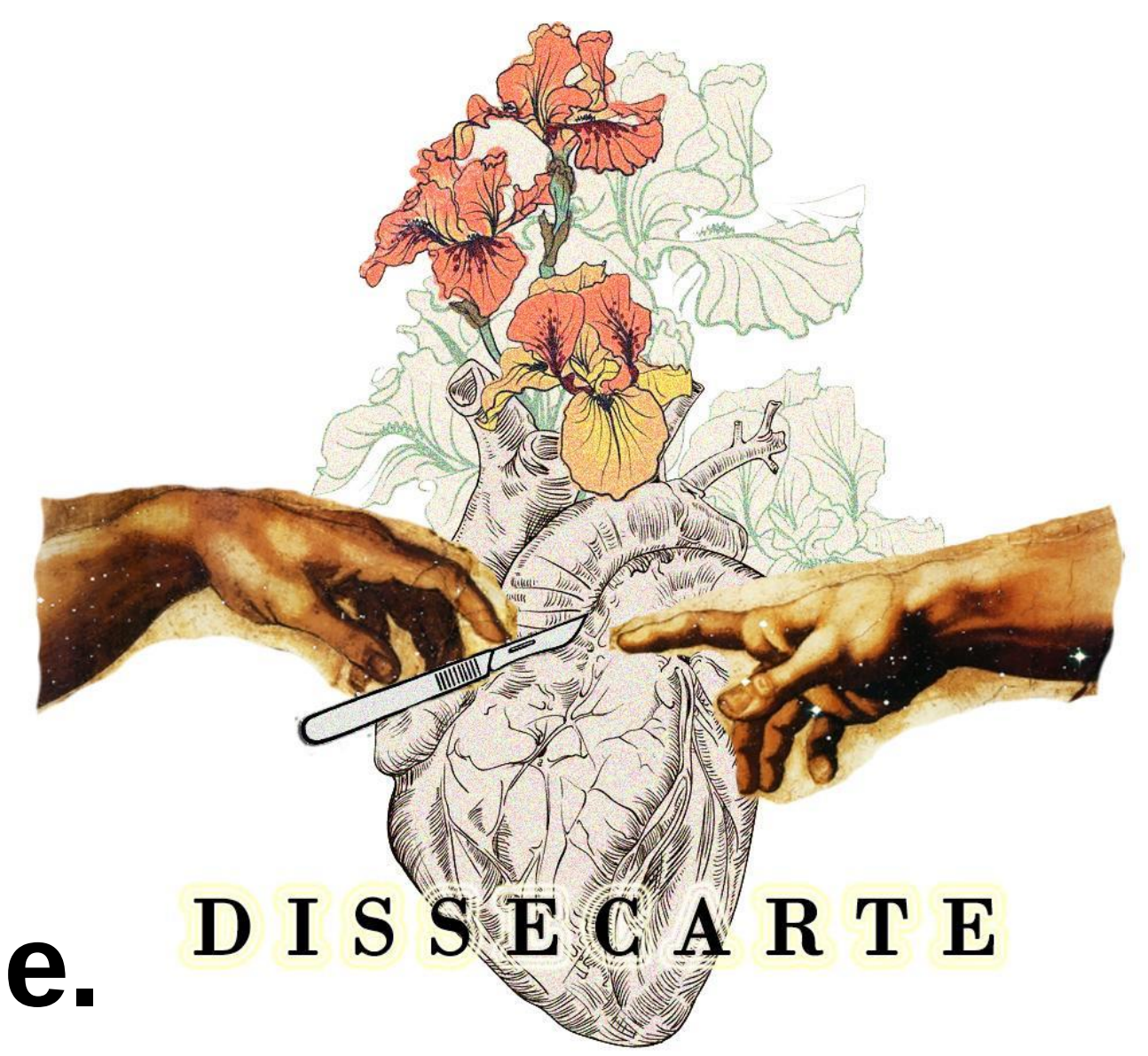

LIMITES:



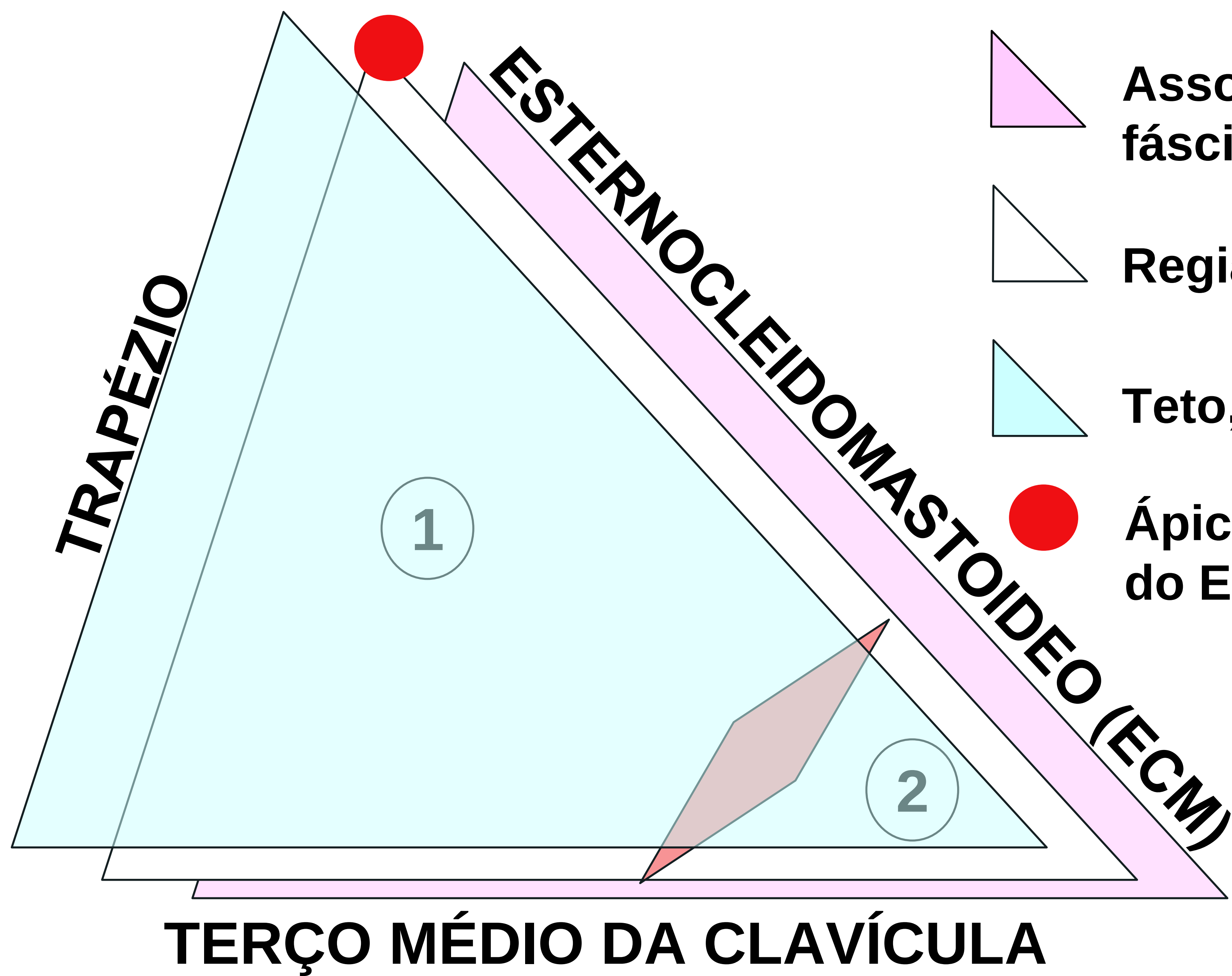

-  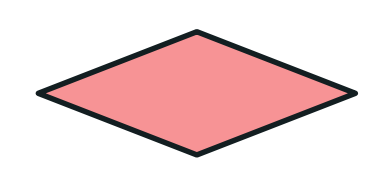 Ventre inferior (VI) do m. Omo-hióide.
-   Assoalho, m.m. cobertos pela lâmina pré-vertebral da fáscia cervical.
-  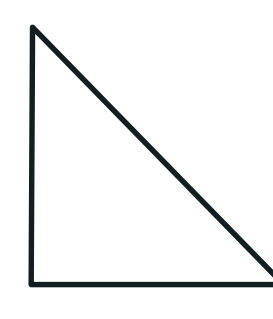 Região Cervical Lateral.
-  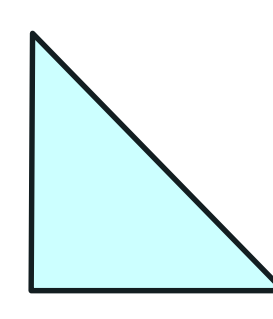 Teto, lâmina superficial da fáscia cervical.
-   Ápice, na linha nugal superior do occipital (encontro do ECM e Trapézio)

- 1** Trígono Occipital.
- 2** Trígono Omoclavicular.

Músculos:

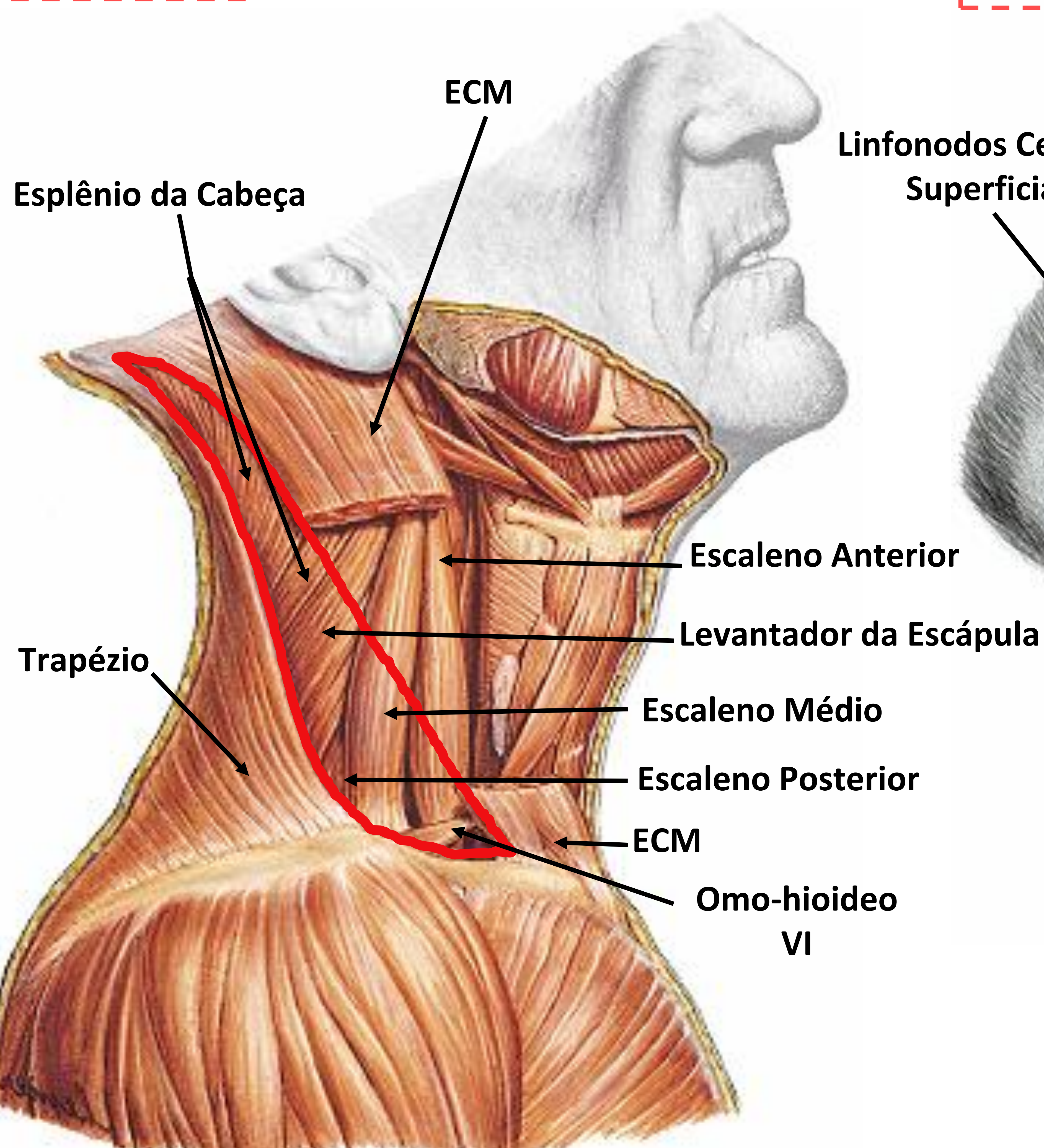

Linfonodos:





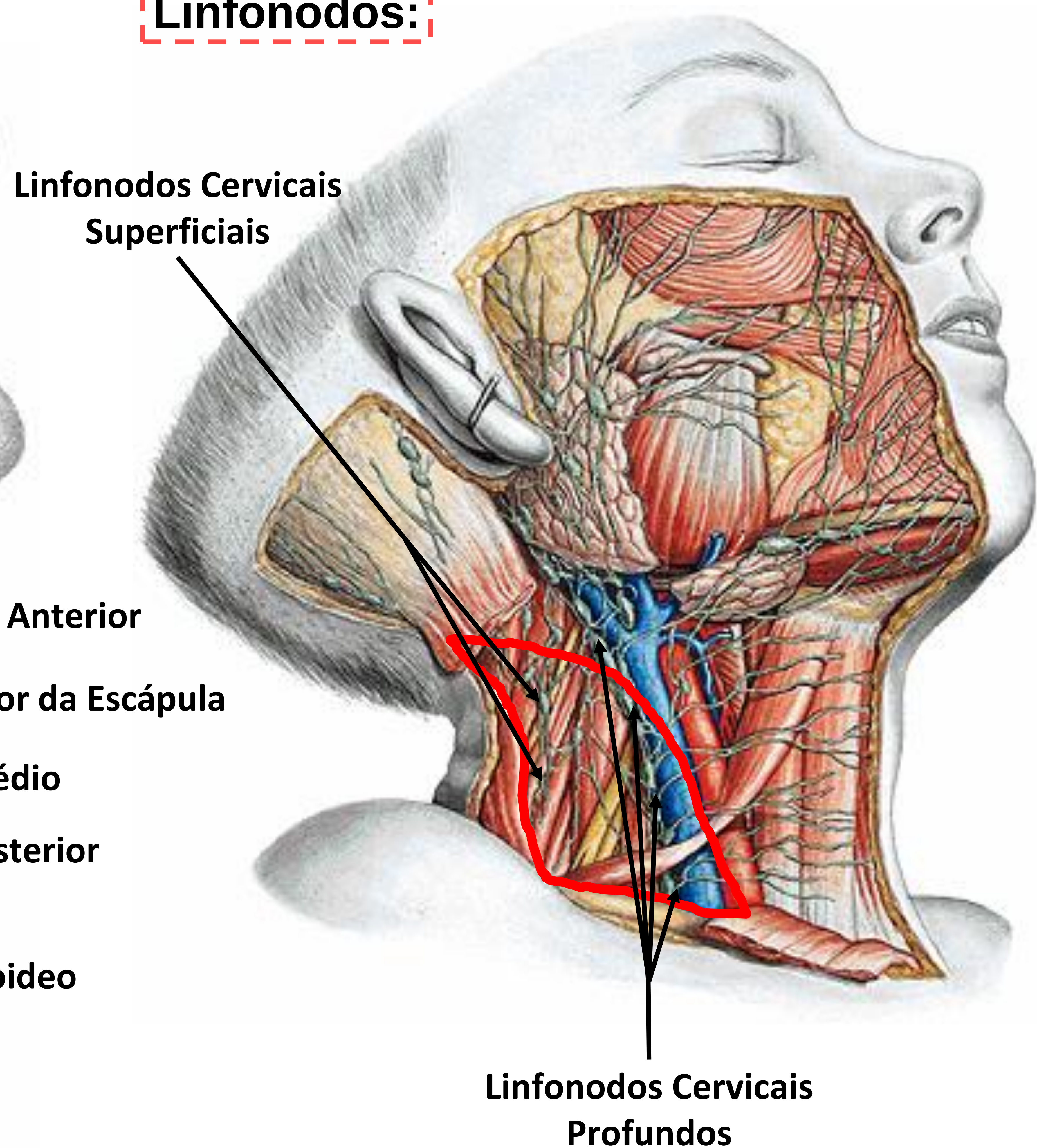

Vasos e Nervos:



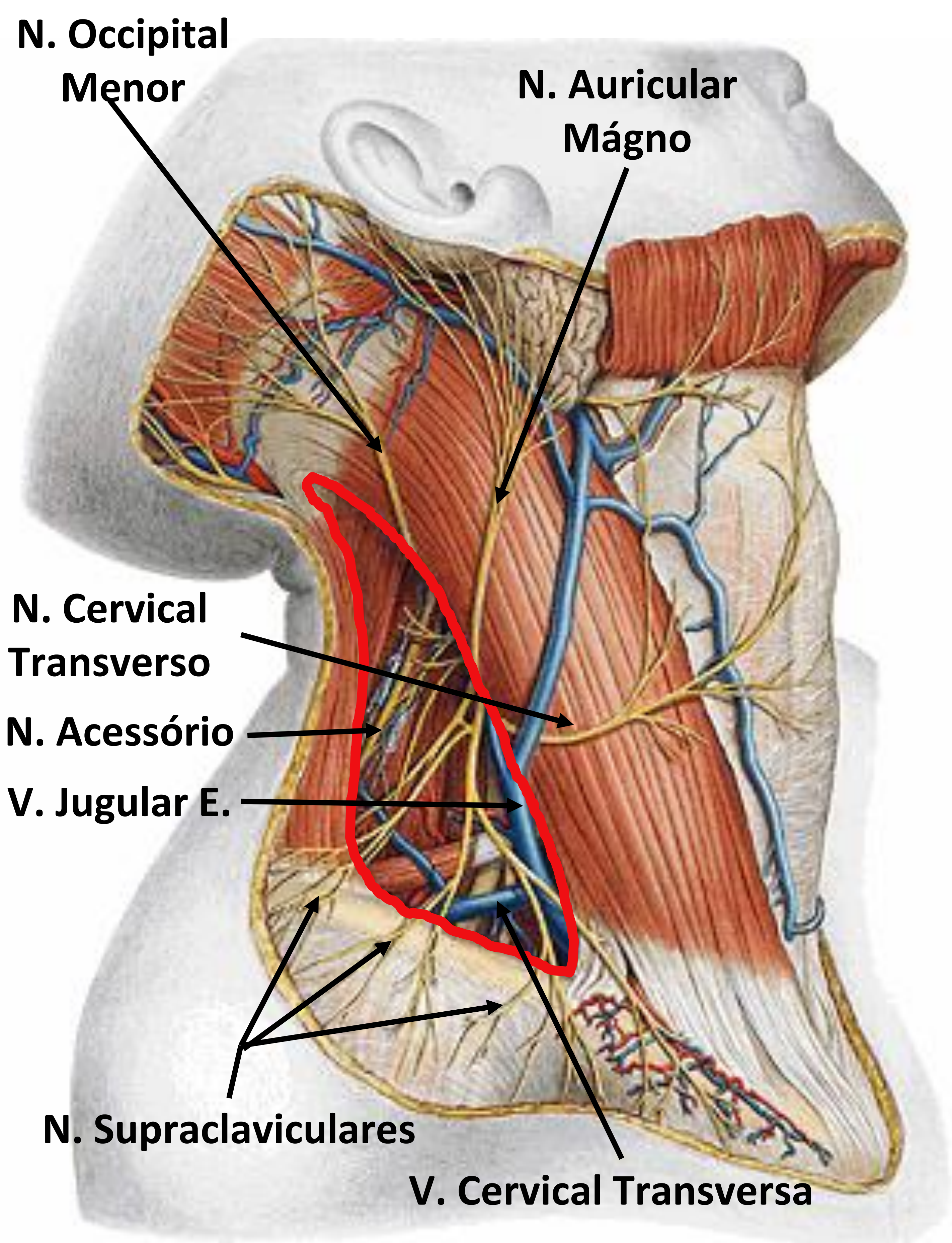

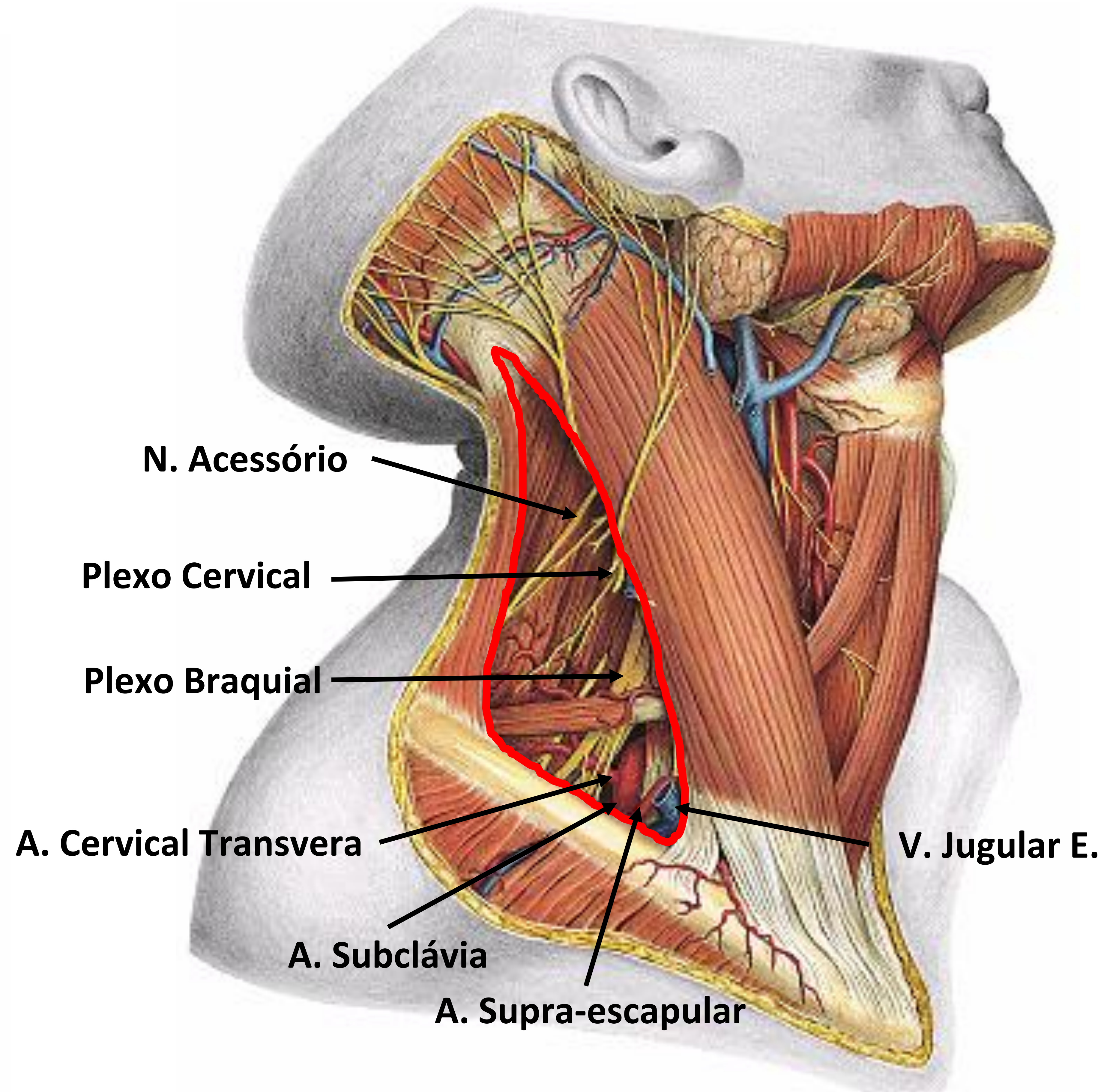

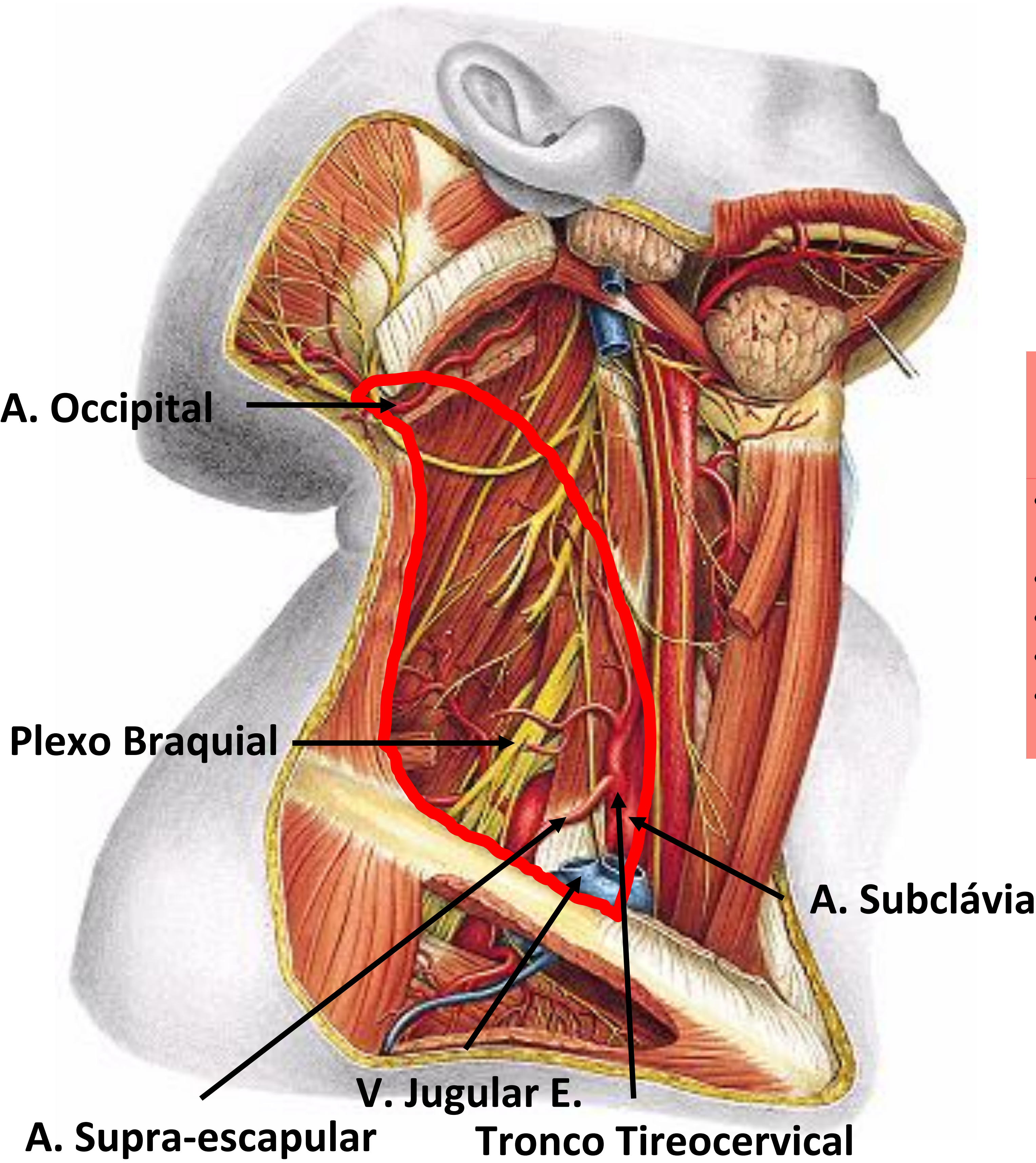

Artéria (A.)	Veia (V.)	Nervo (N.)	Linfonodo
- Tronco Tireocervical - Supraescapular - Cervical Transversa - Occipital - Subclávia	- Veia Jugular E. - Subclávia	- Acessório - Plexo Braquial - Supra Escapular - Plexo Cervical	- Cervicais Superficiais - Cervicais Profundos