O Sistema linfático consiste:

- 1 Capilares linfáticos (fundos cegos) que se iniciam na periferia; →
- 2 Vasos linfáticos com linfonodos interpostos; → □
- 3 Grandes troncos linfáticos (Ducto torácico e Ducto linfático direito). □

ESÔFAGO



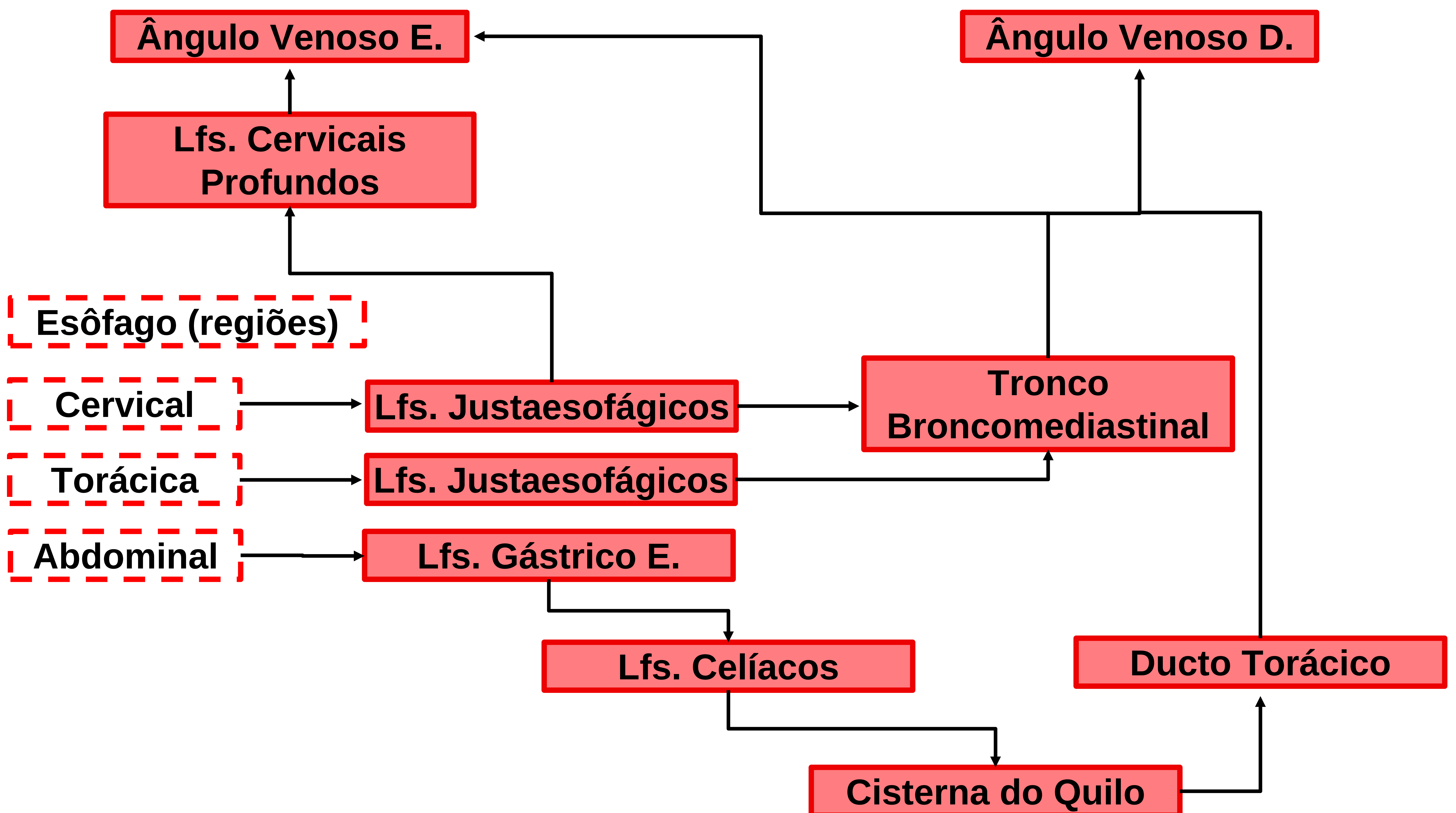

ESTÔMAGO



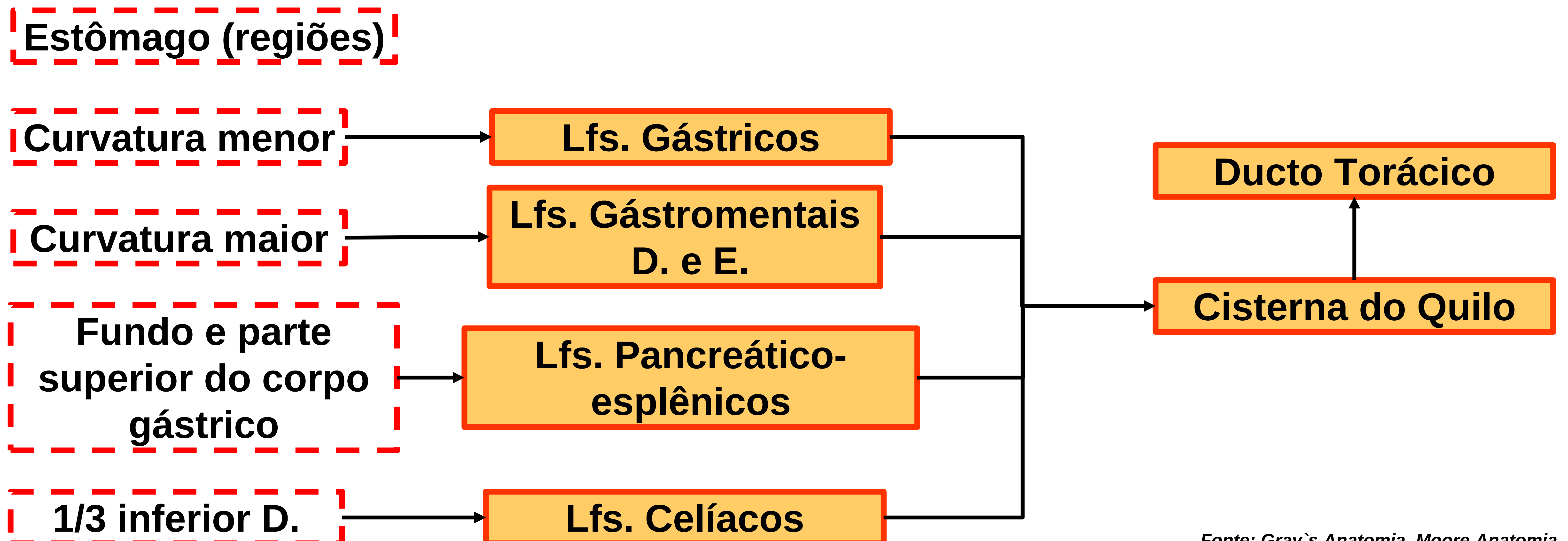

INTESTINO DELGADO

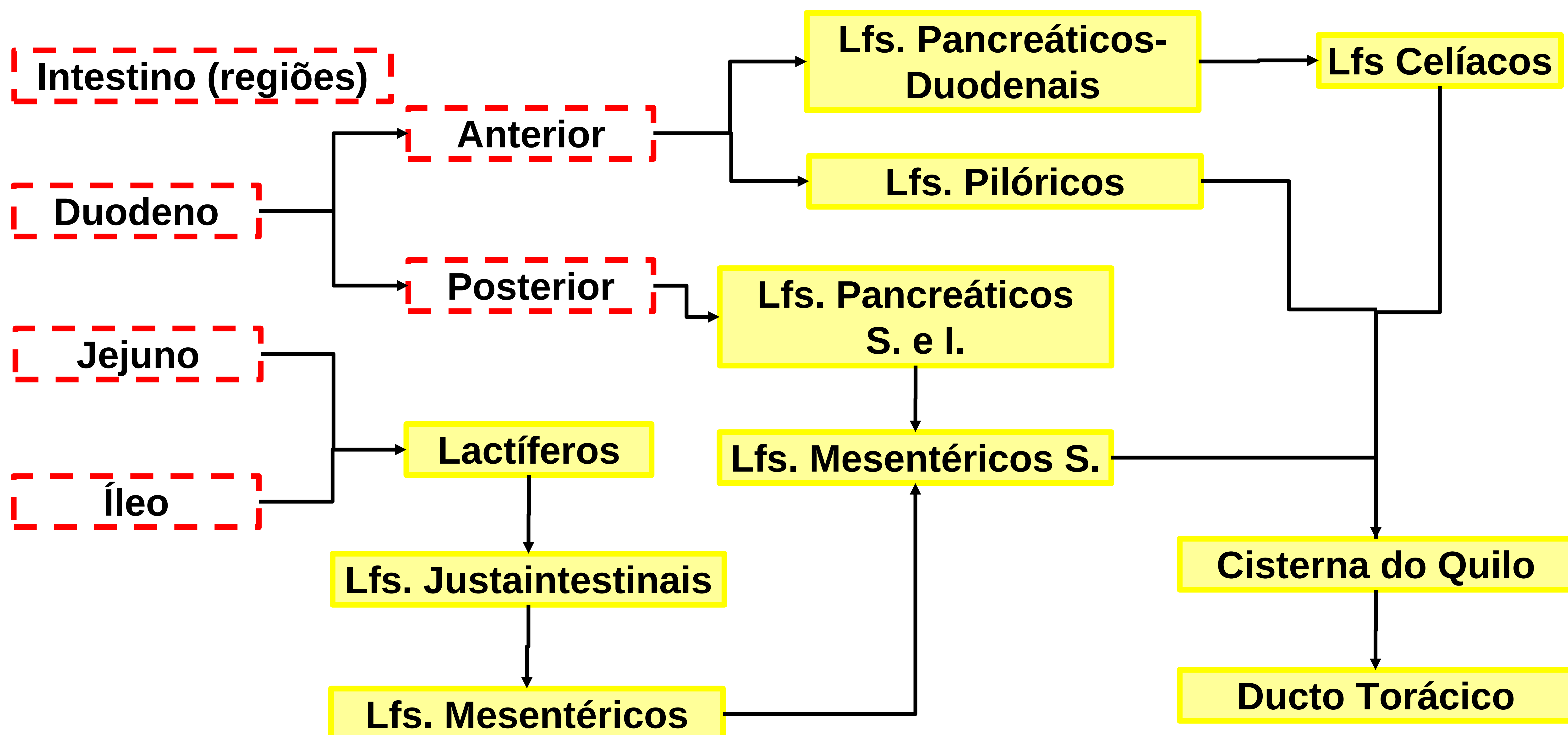

INTESTINO GROSSO

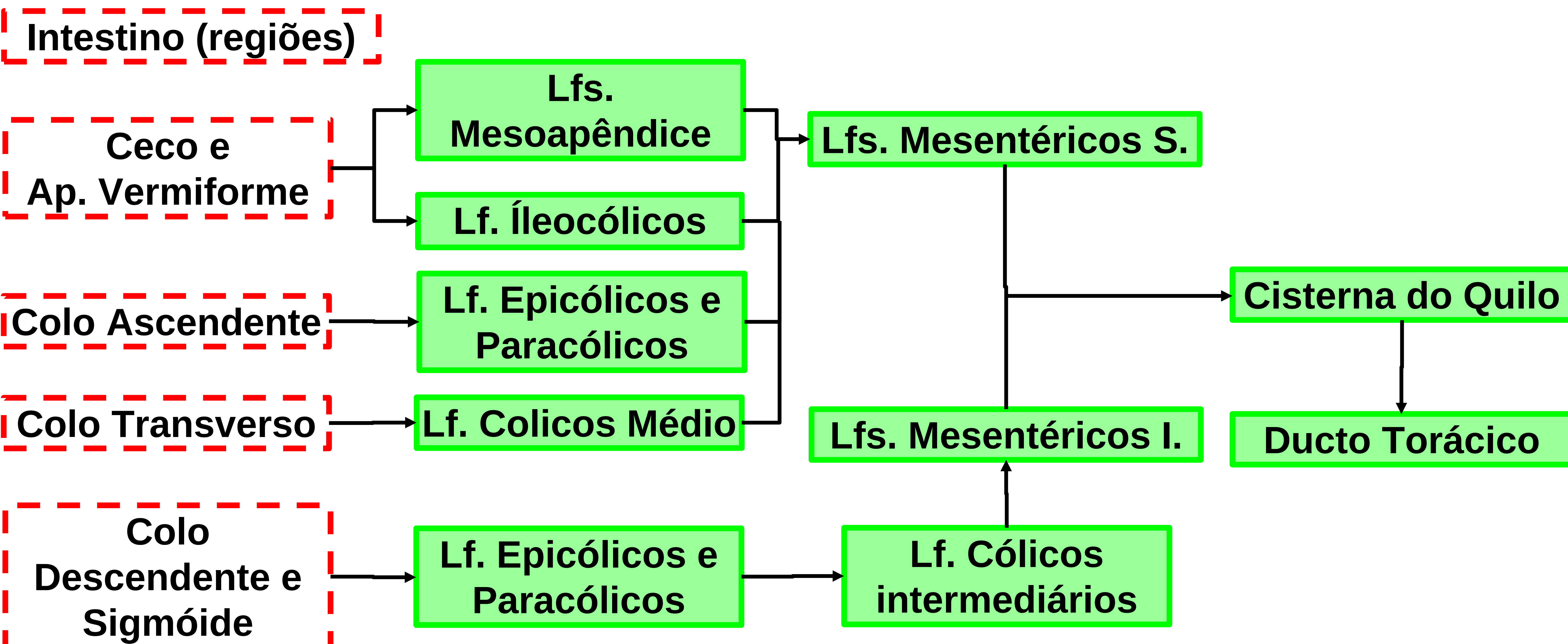

RETO E CANAL ANAL



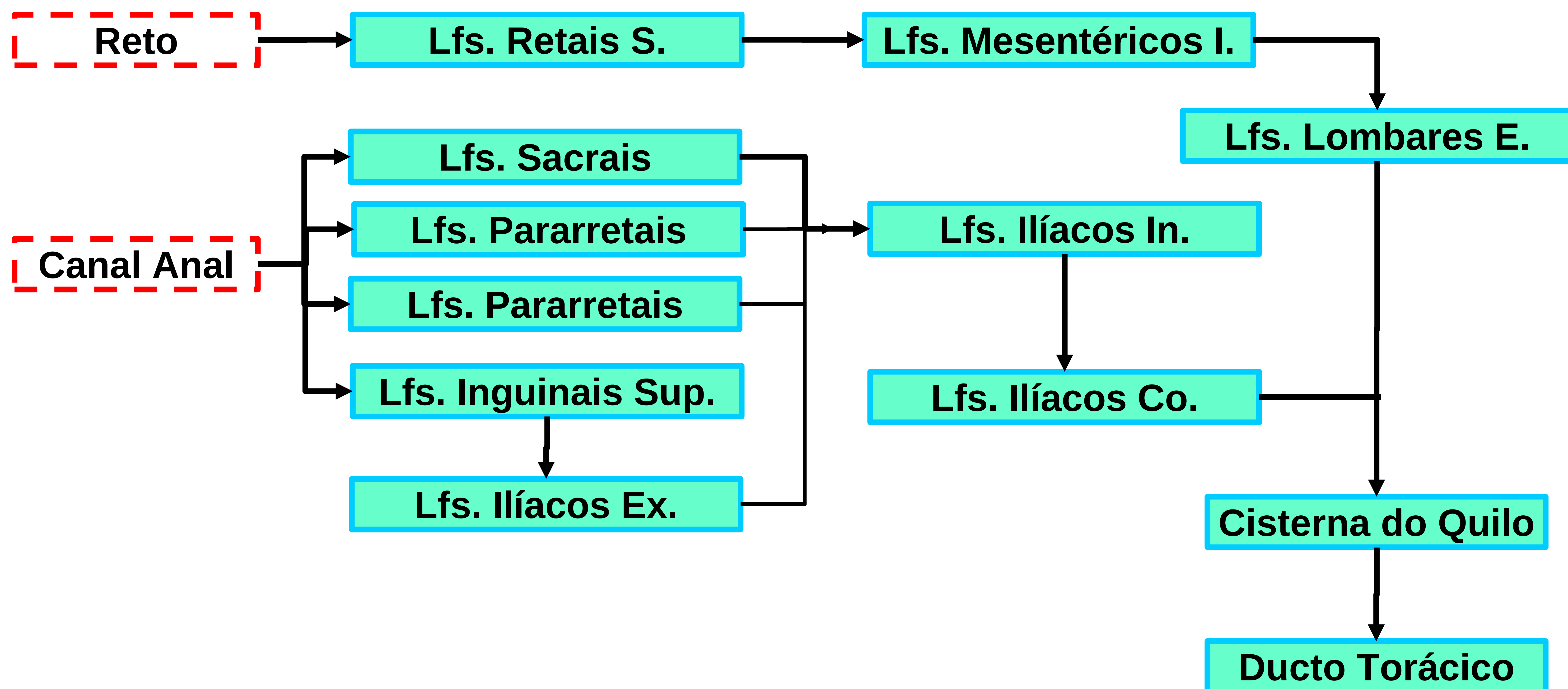

BAÇO

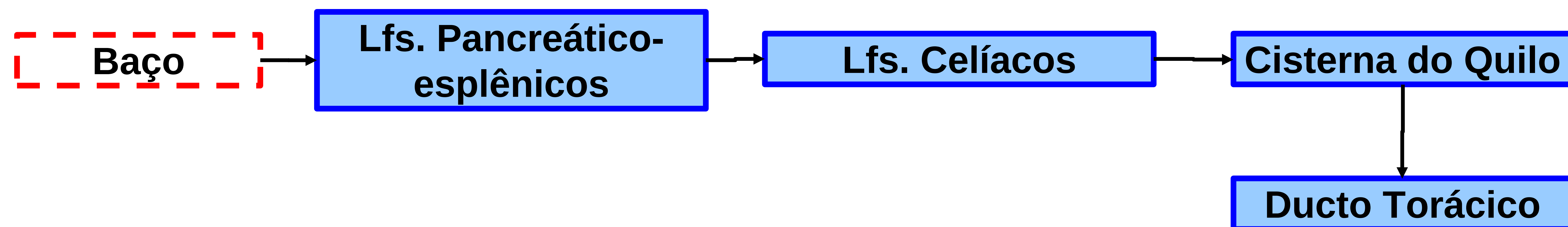

PÂNCREAS

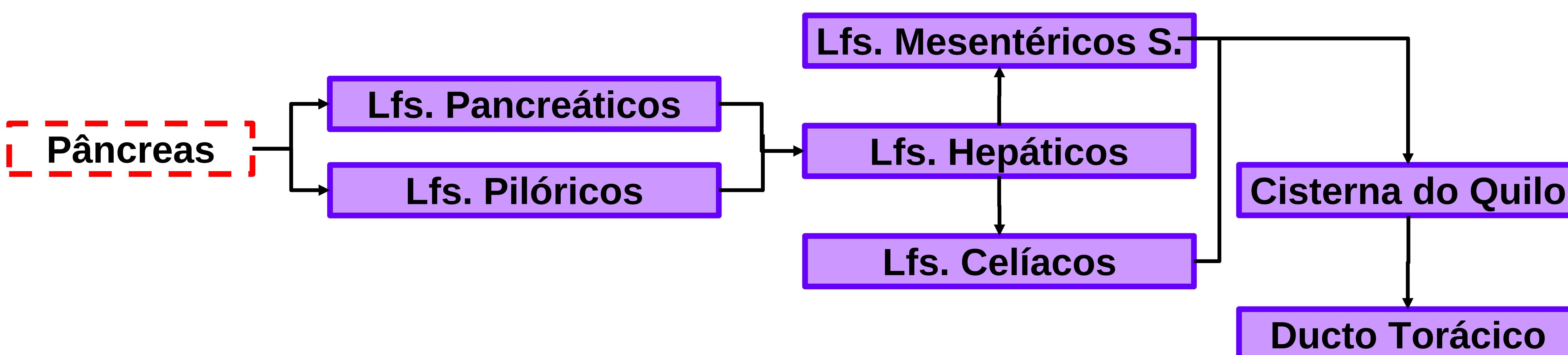

FÍGADO

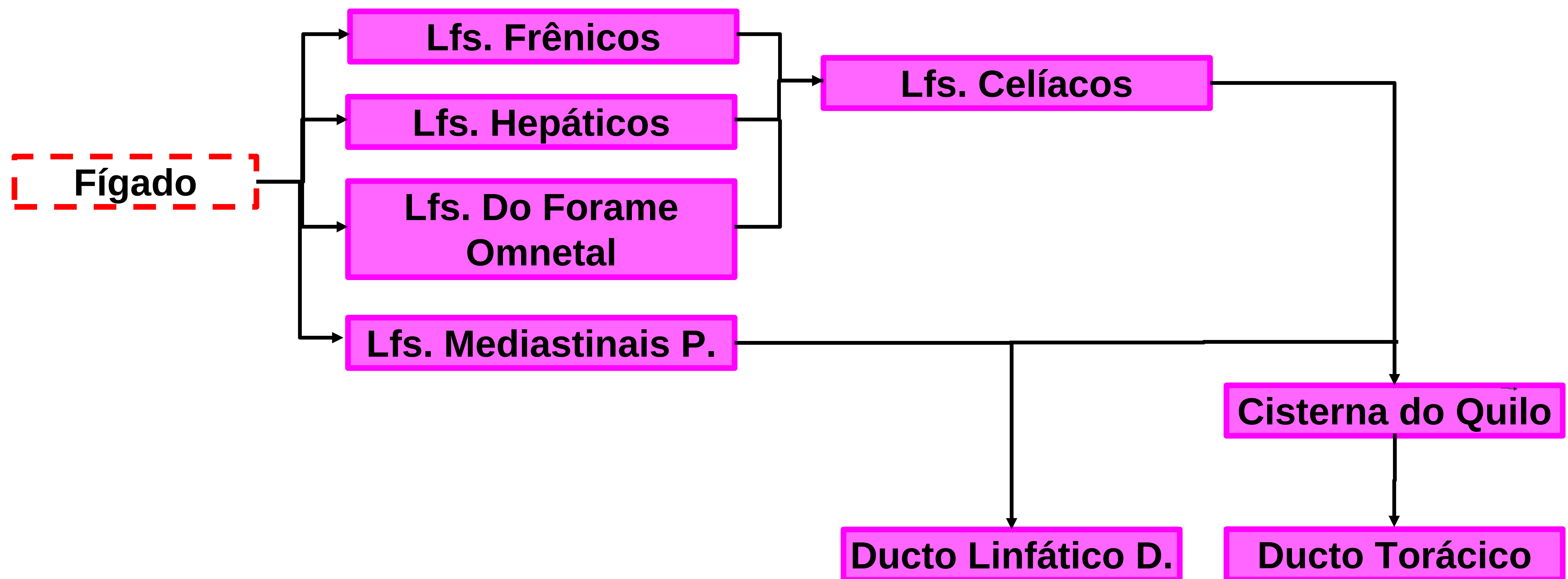

VISÍCULA BILIAR

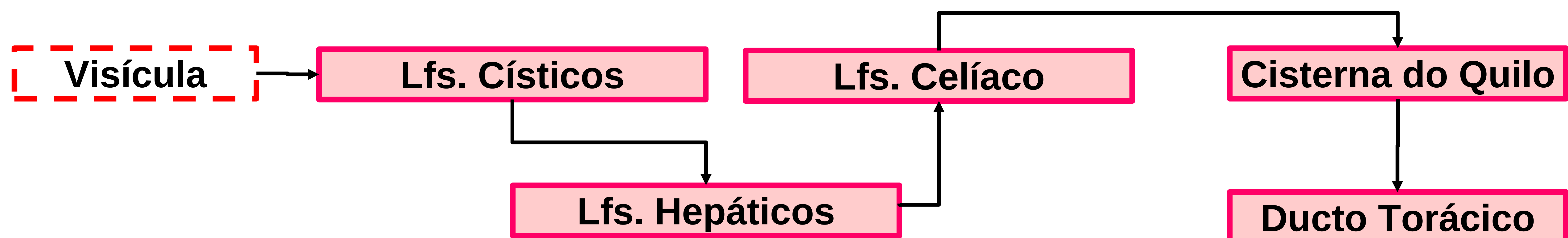

DUCTO COLÉDOCO





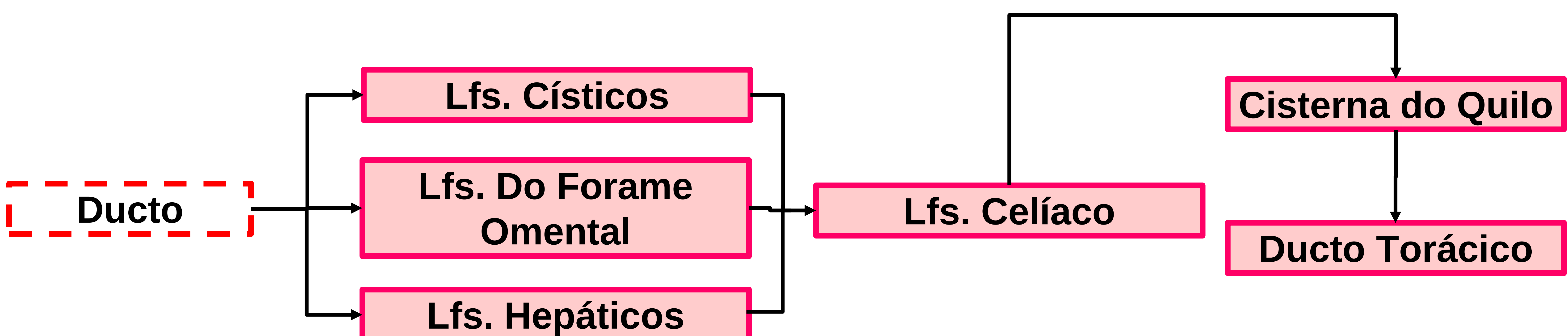

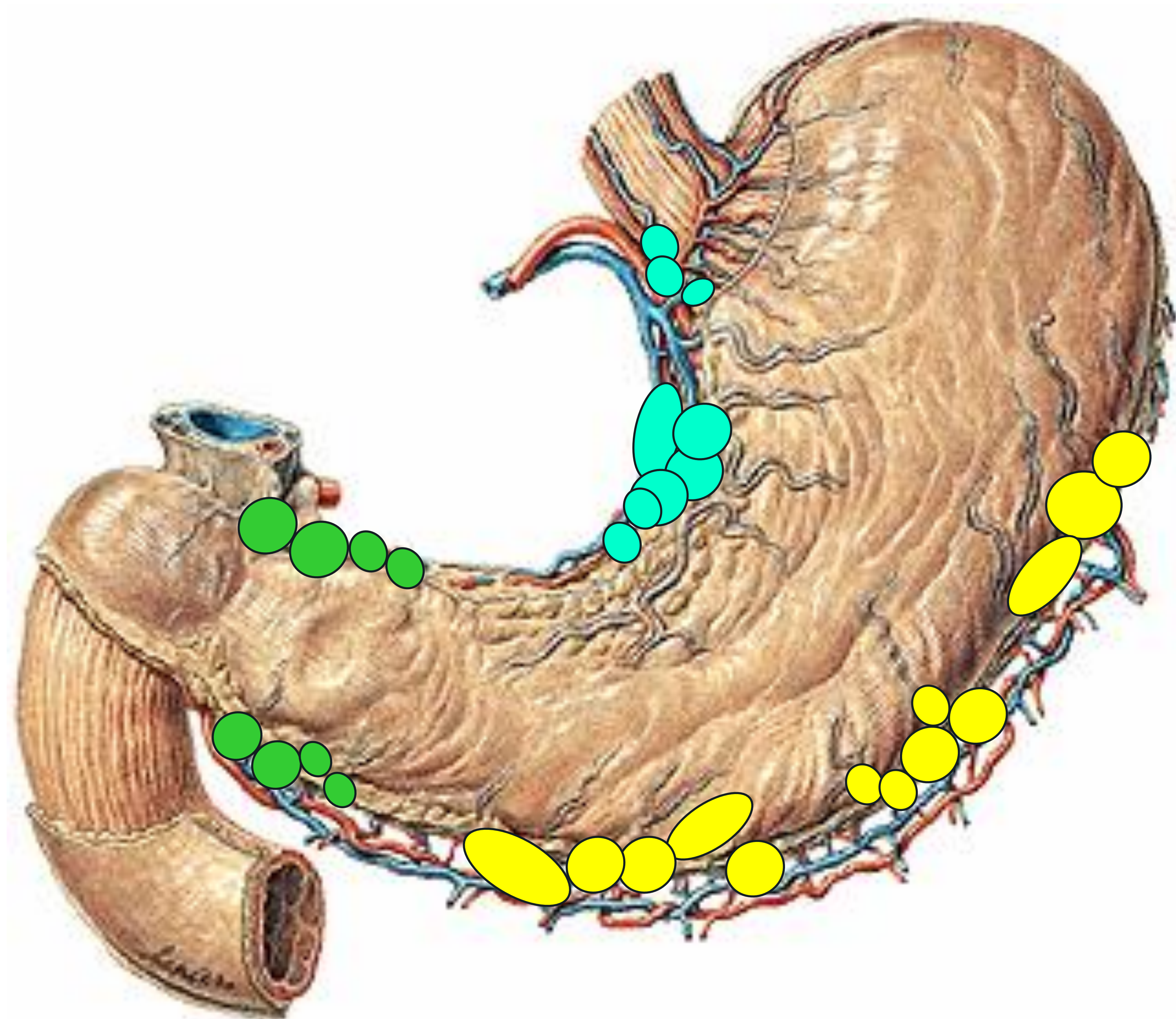

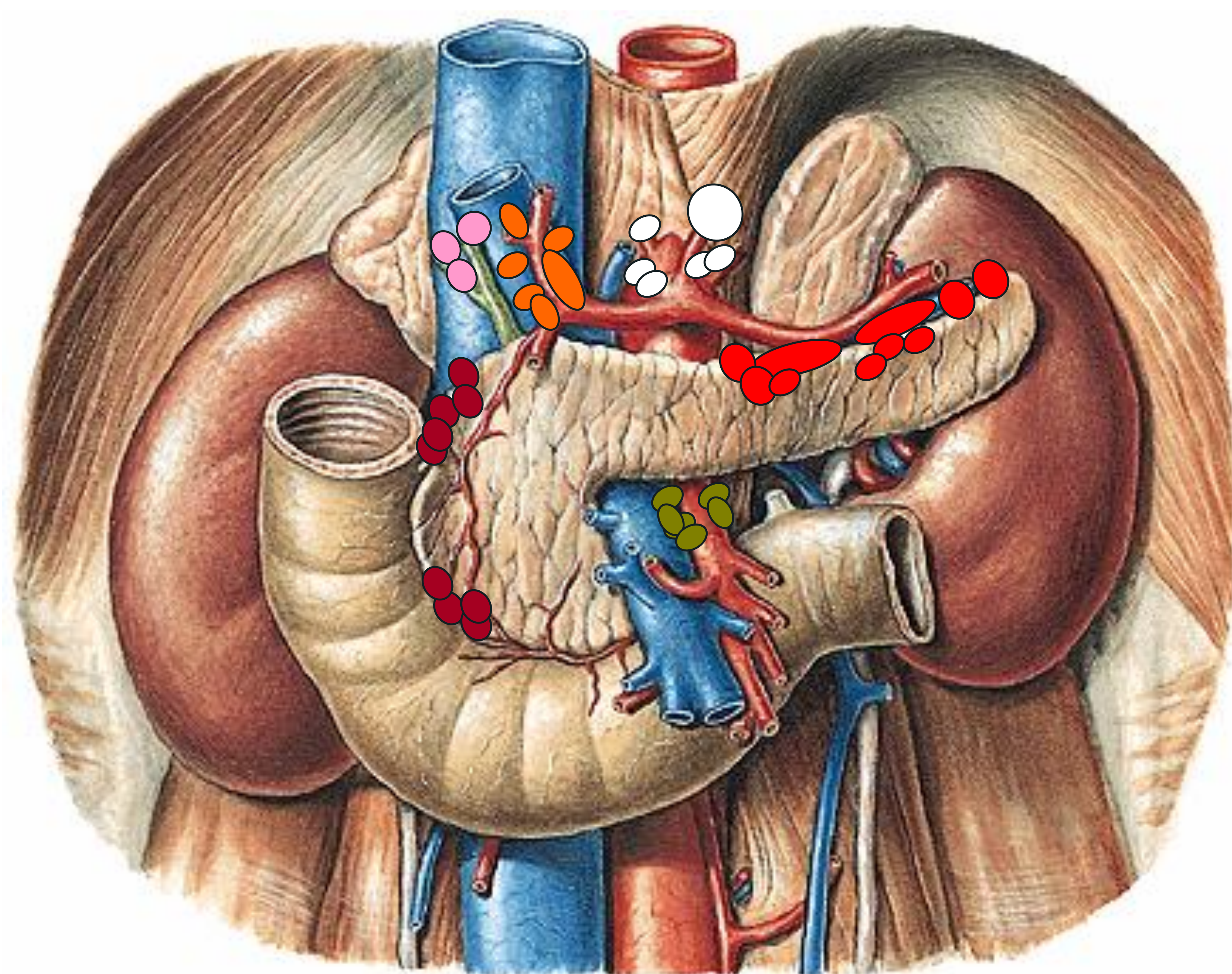

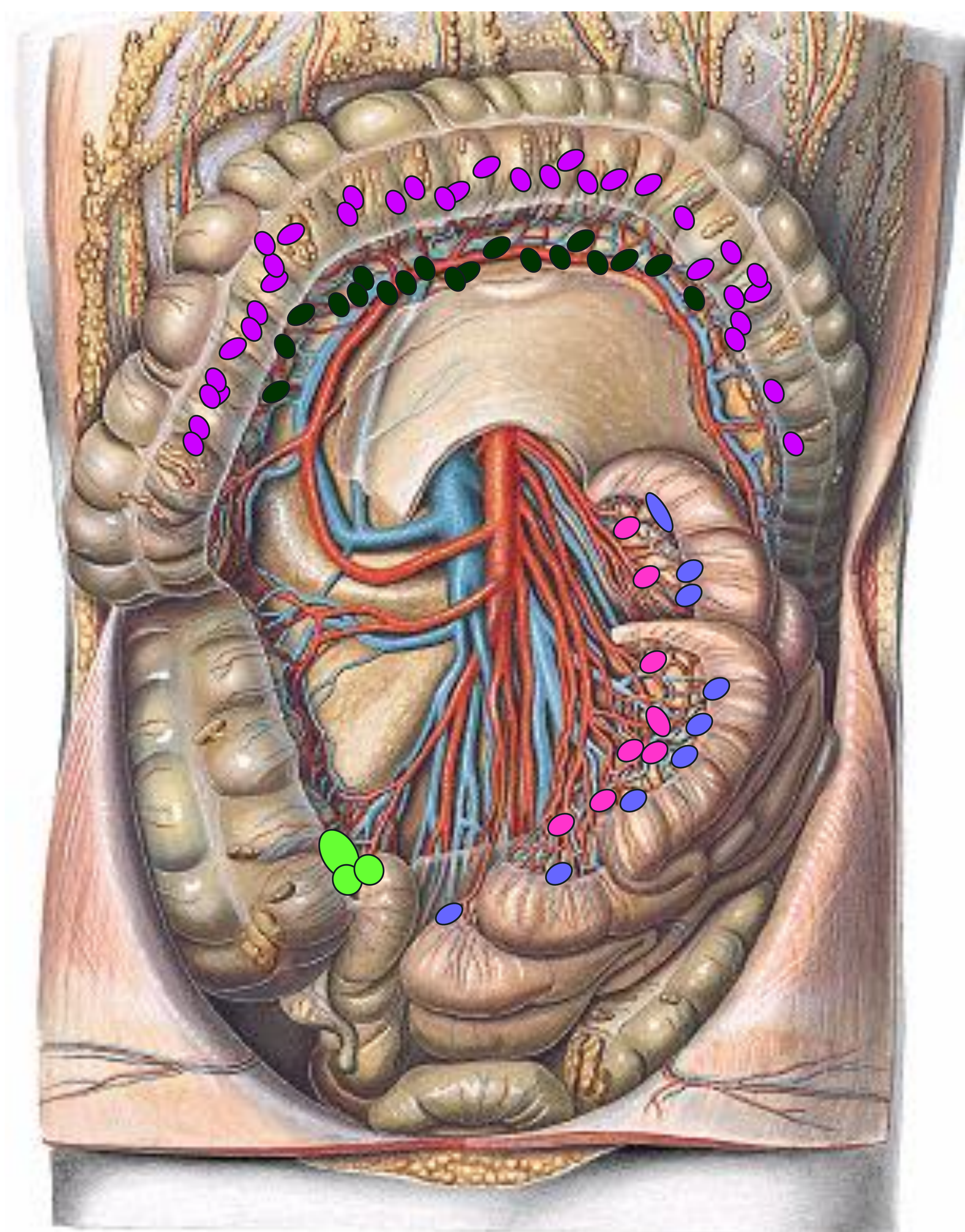

Legenda	
D.	Direito
Co.	Comum
E.	Esquerdo
I.	Inferior
In.	Interno
Lfs.	Linfonodos
S.	Superior
Sup.	Superficial

Linfonodos	
	 Gastromentais
	 Pilóricos
	 Gástricos
	 Justaintestinais
	 Mesentéricos
	 Pancreáticos-duodenais
	 Pancreáticos-esplênicos
	 Célicos
	 Hepáticos
	 Cístico
	 Íleocólico
	 Epicólicos
	 Paracólicos
	 Mesentérico Superior



[Ducto Linfático D.]

[Ducto Torácico]

[Cisterna do Quilo]

[Troncos
Abdominais]

[Troncos
Intestinais]

[Gânglios Pélvicos
Parietais e
Viscerais]

[Gânglios
Inguinais]

[Vasos Linfáticos]